1 Level: C6/7

King Cobra® & Copperhead® Cage

49 y/o WF with Radiculopathy & Triceps Weakness



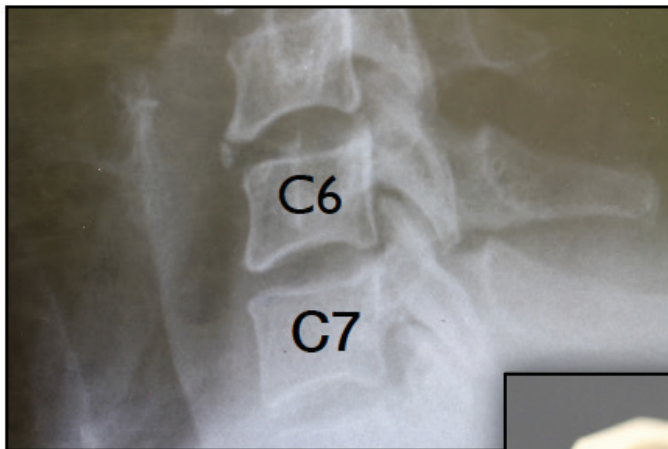

Pre-Op



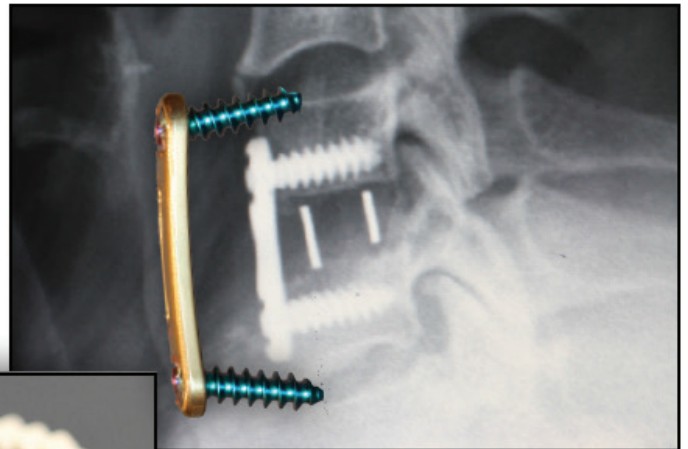

Post-Op



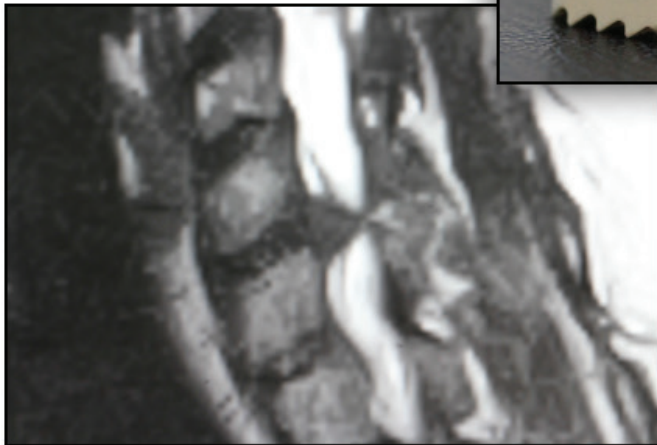

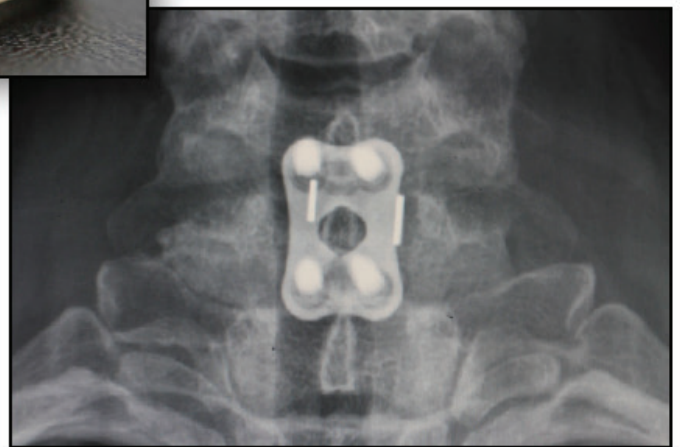

2 Level: C4/5 & C5/6

King Cobra® & Copperhead® Cage

43 y/o WF with Disk Herniation & Biceps Weakness



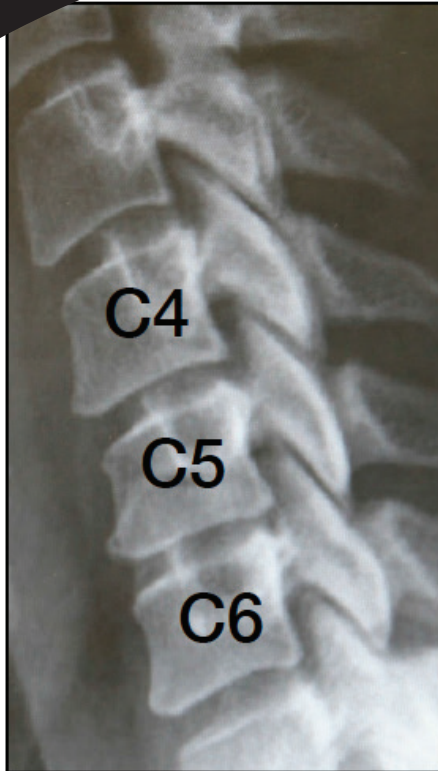

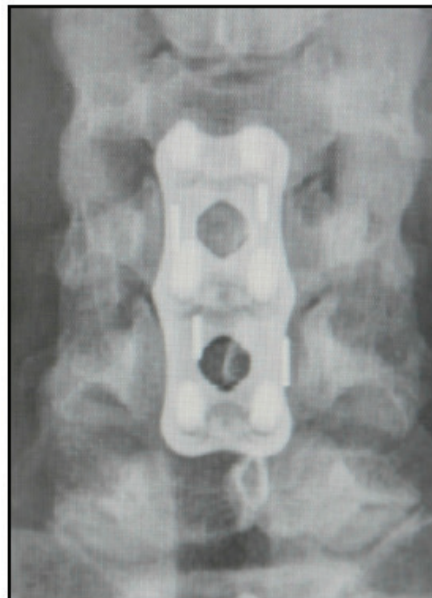

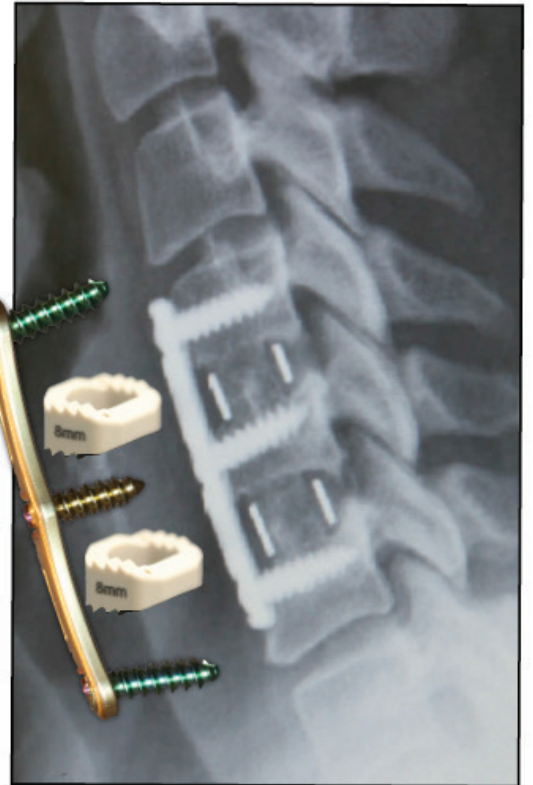

2 Level: C5/6 & C6/7

King Cobra® & Copperhead® Cage

50 y/o WF with Severe Left Arm Radiculopathy & Triceps Weakness



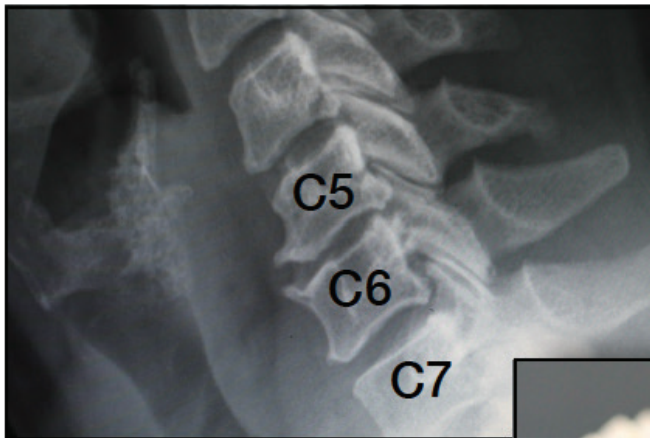

Pre-Op



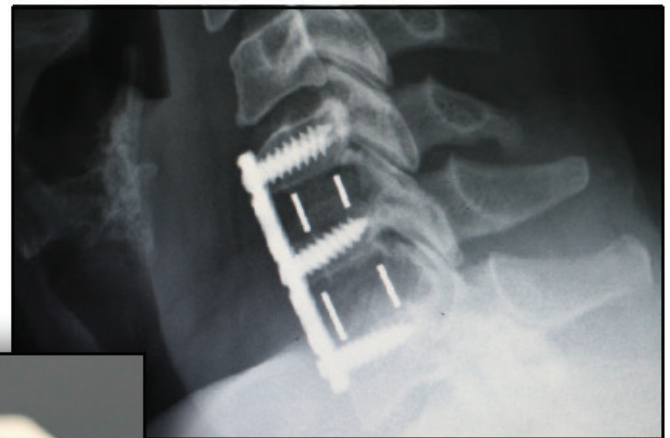

Post-Op



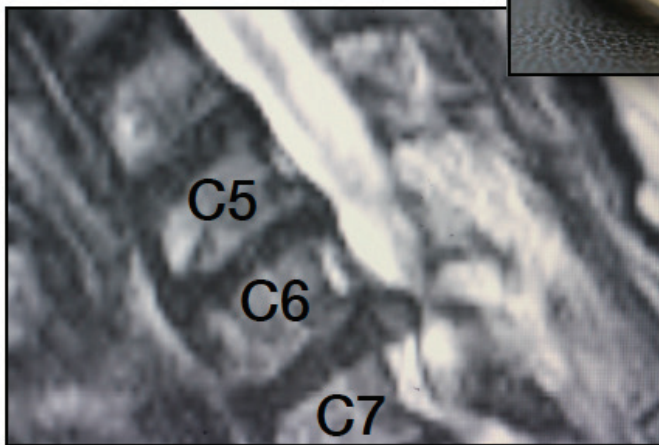

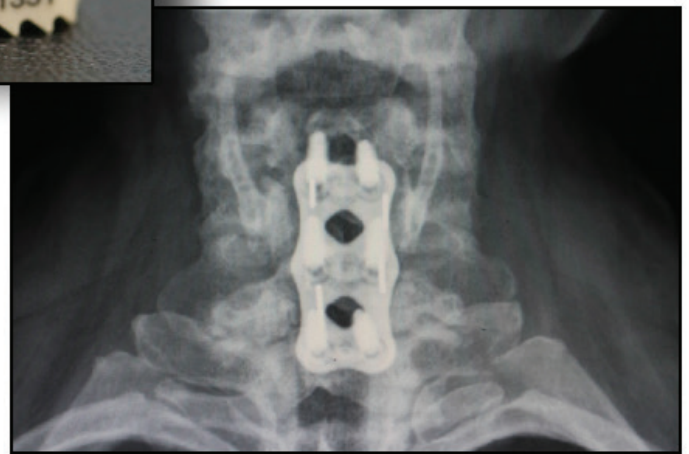

2 Level: C5/6 & C6/7

King Cobra® & Copperhead® Cage

45 y/o WF with Severe Left Arm Radiculopathy & Triceps Weakness



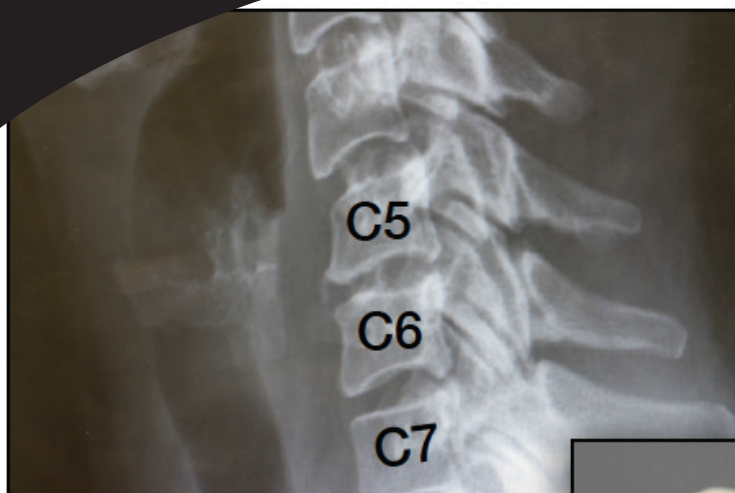

Pre-Op



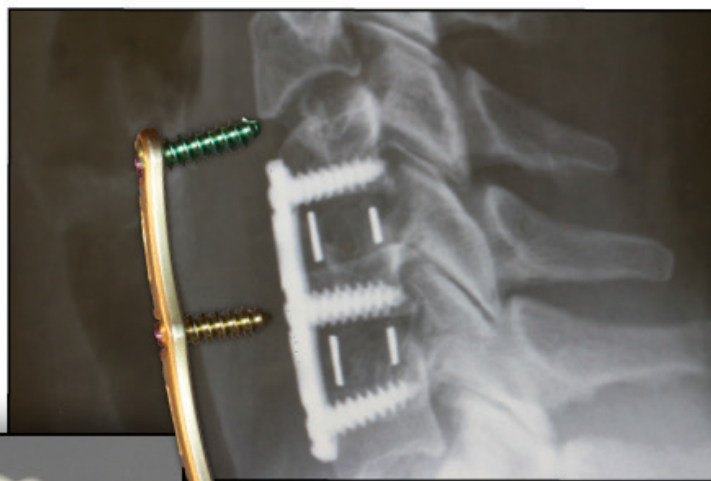

Post-Op

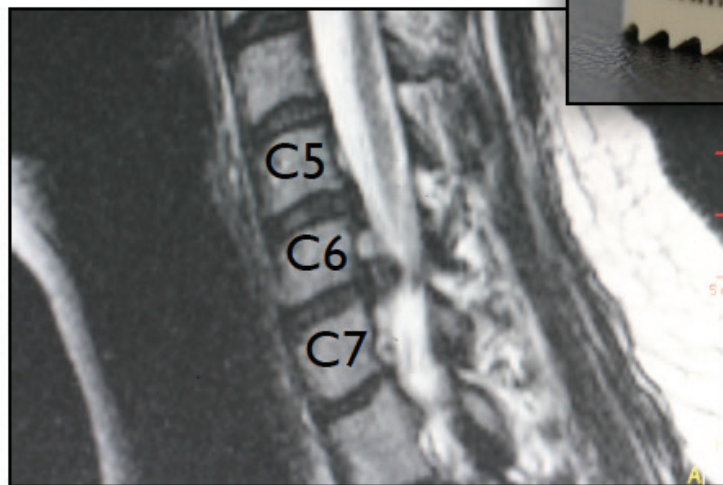

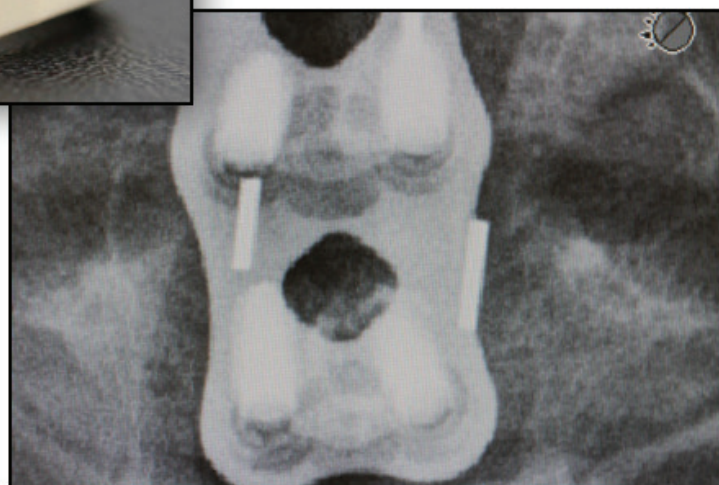

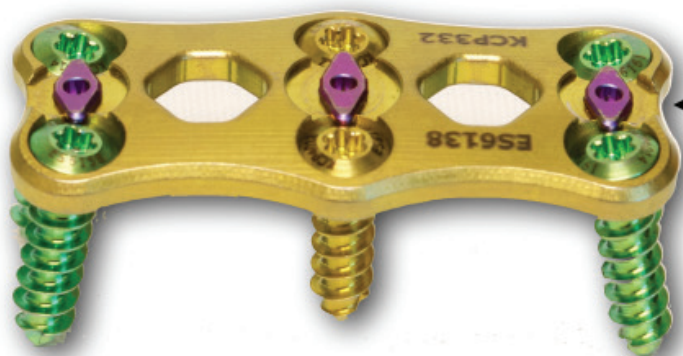

Texas Twister

2 Level: C5/6 & C6/7

King Cobra® & Copperhead® Cage

64 y/o WM with CDD & Right Arm Radiculopathy



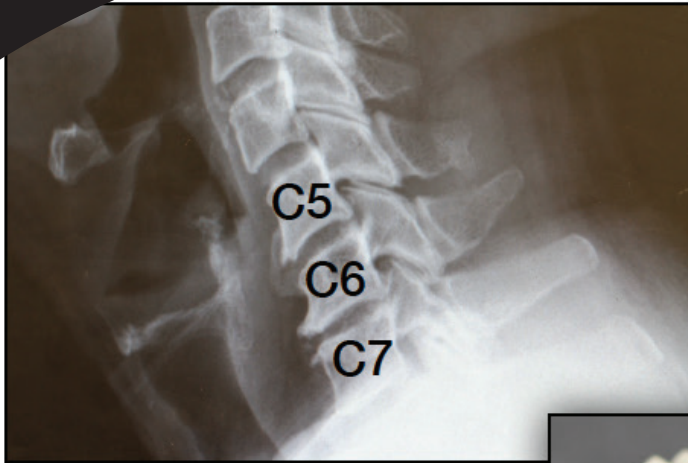

Pre-Op



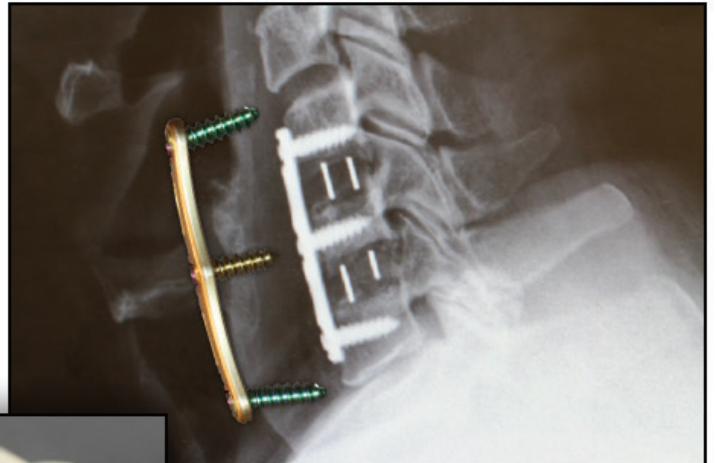

Post-Op



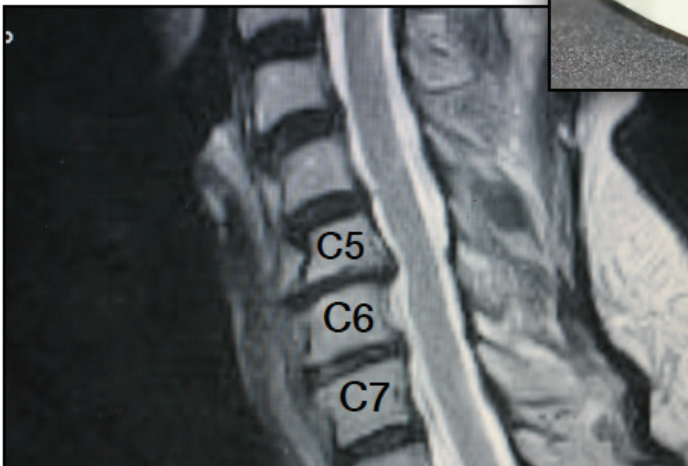

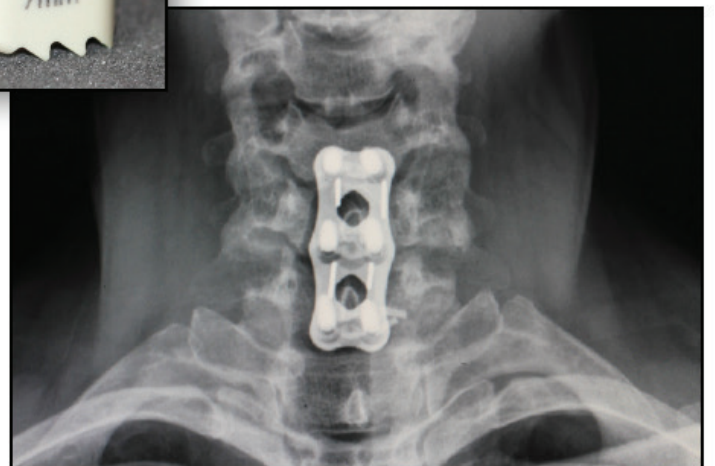

3 Level: C4/5, C5/6 & C6/7

King Cobra® & Copperhead® Cage

37 y/o BF with Multi-Level Stenosis &
Right Arm Radiculopathy



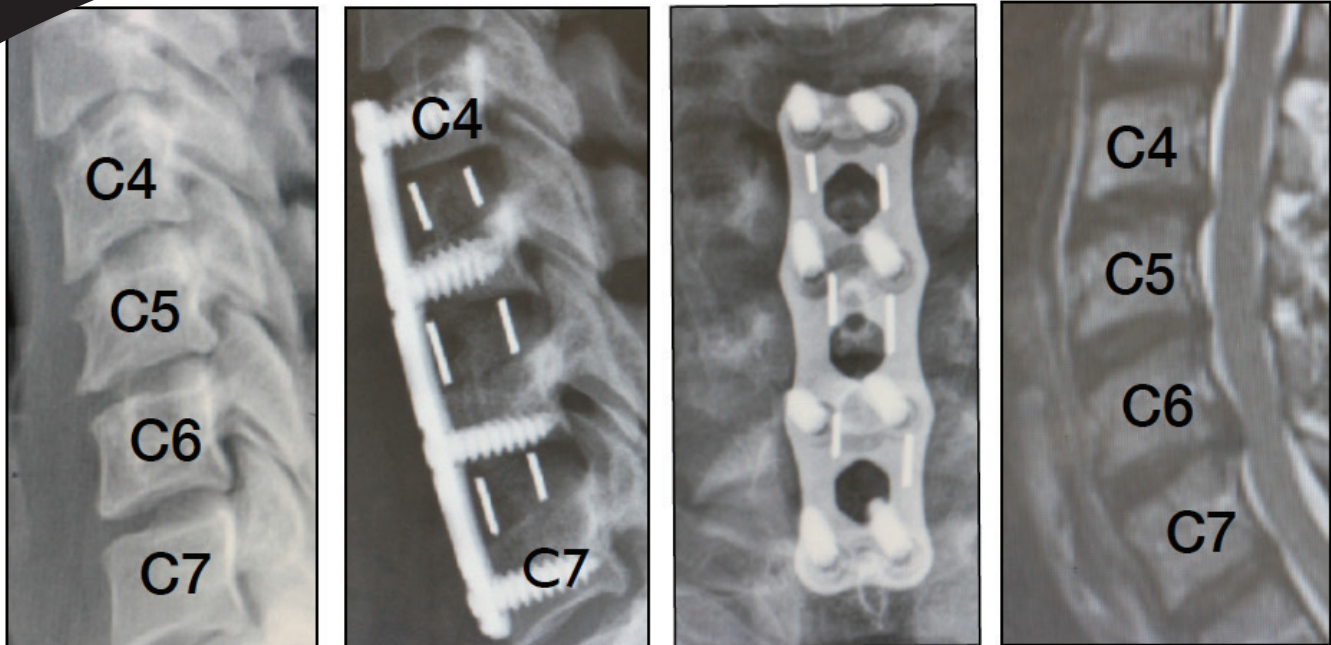

Pre-Op

*49y/o WF with Multi-Level Stenosis



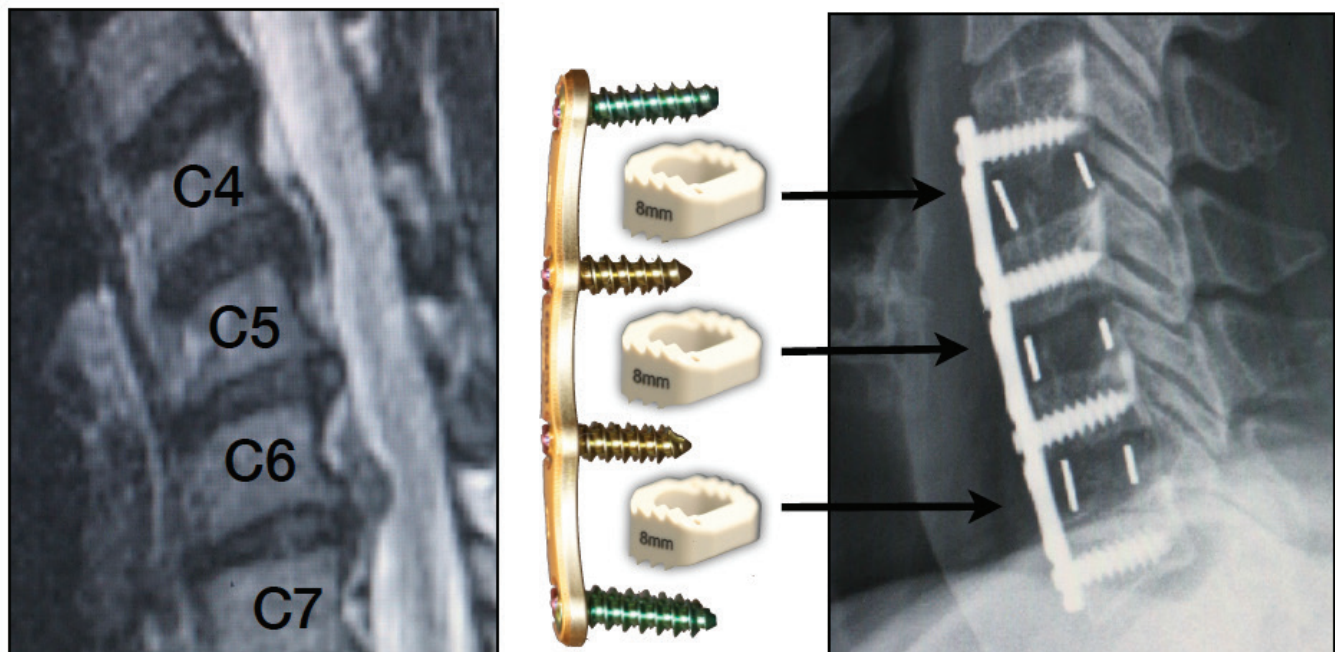

Pre-Op

Updated 02/17/15

Post-Op

3 Level: C4/5, C5/6 & C6/7

King Cobra® & Copperhead® Cage

61 y/o Multi-Level Stenosis C4-7



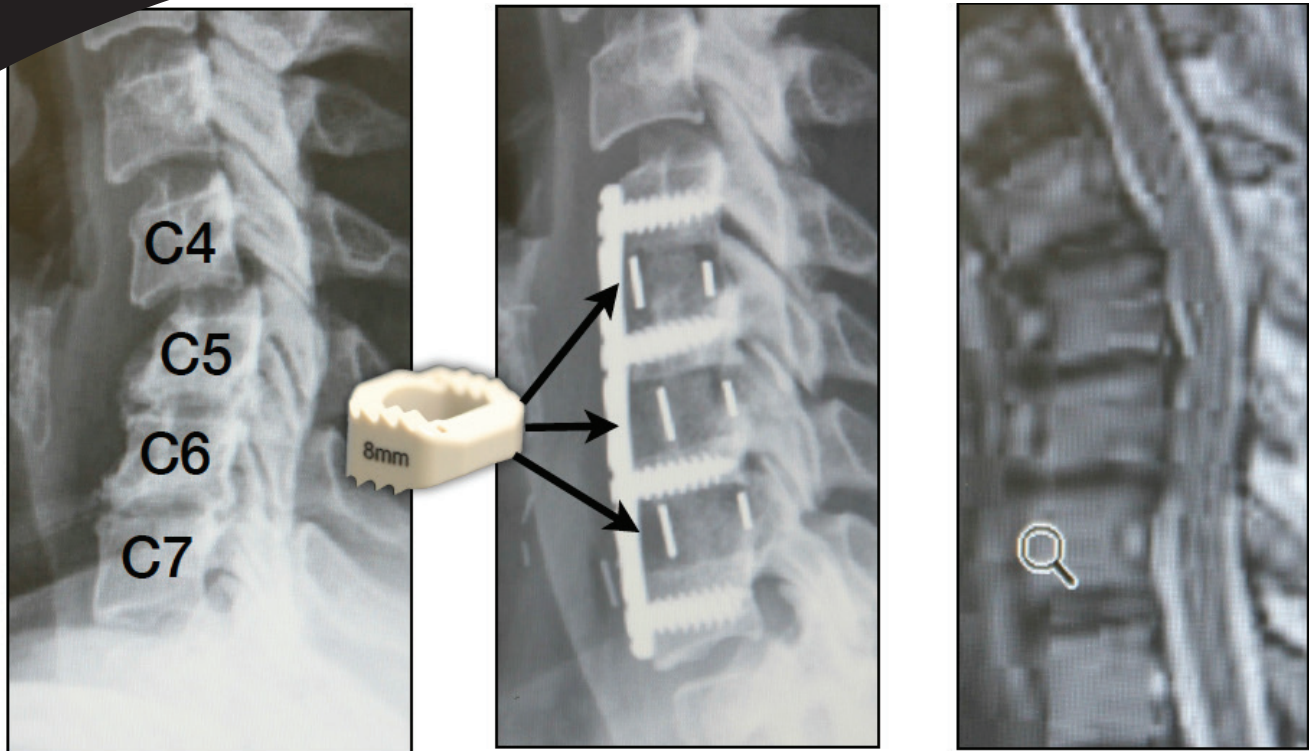

*59y/o Multi-level Stenosis C4-7



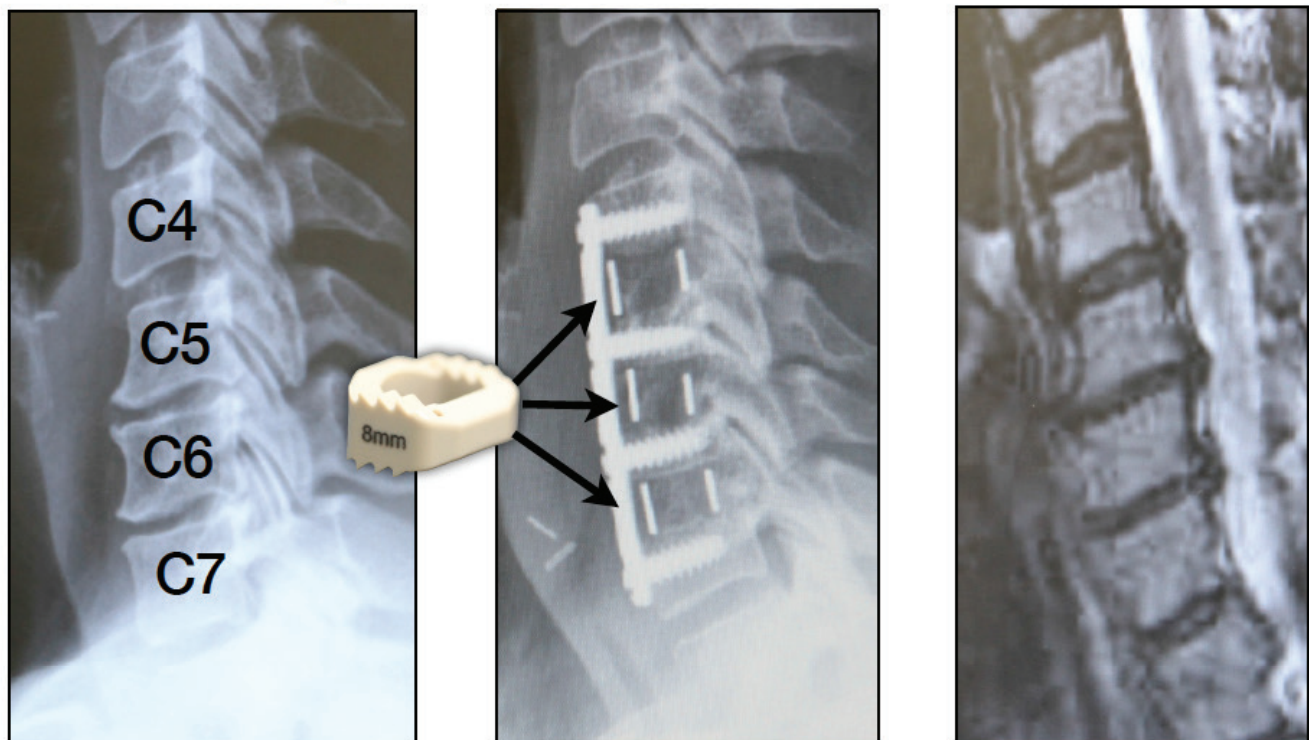

3 Level: C4/5, C5/6 & C6/7

King Cobra® & Copperhead® Cage

66 y/o Multi-Level Stenosis C4-7



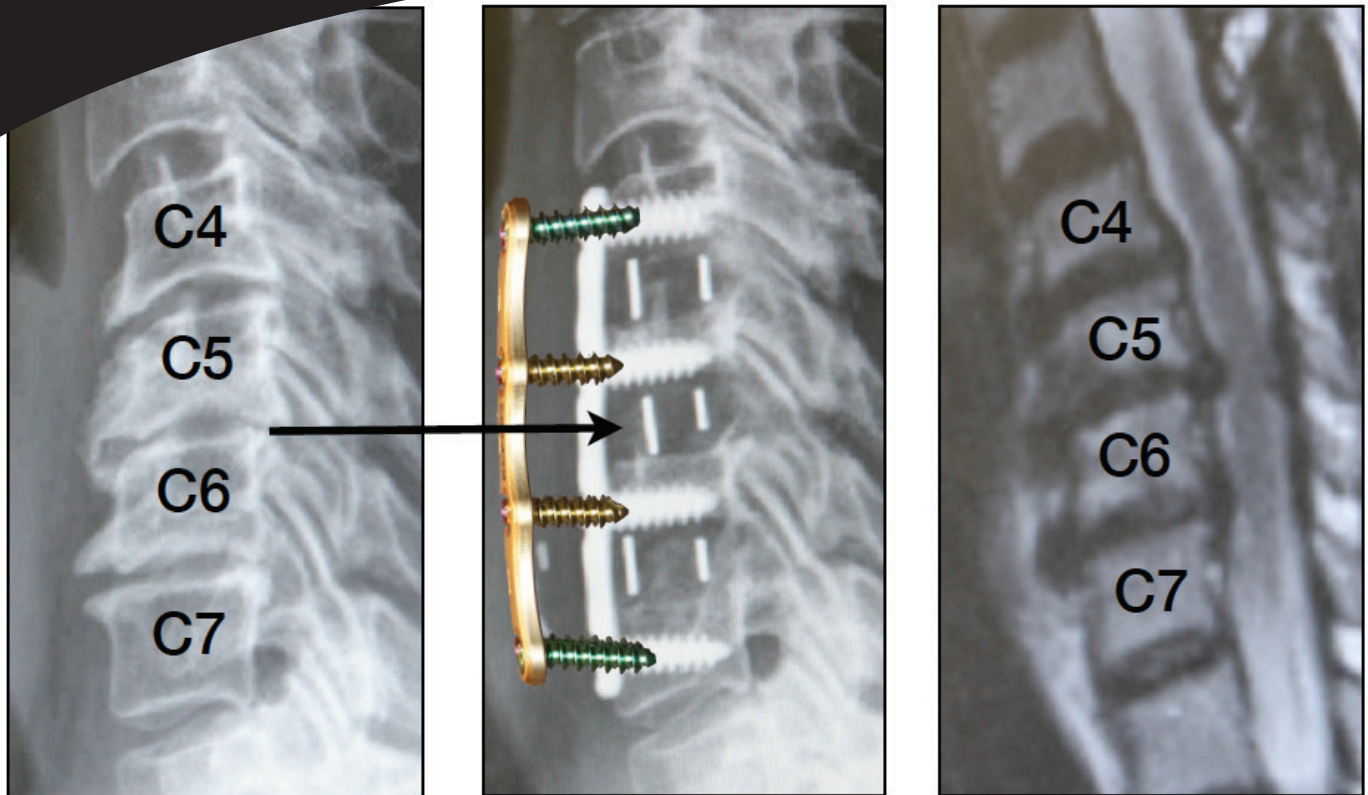

*62y/o Multi-level Stenosis C4-7



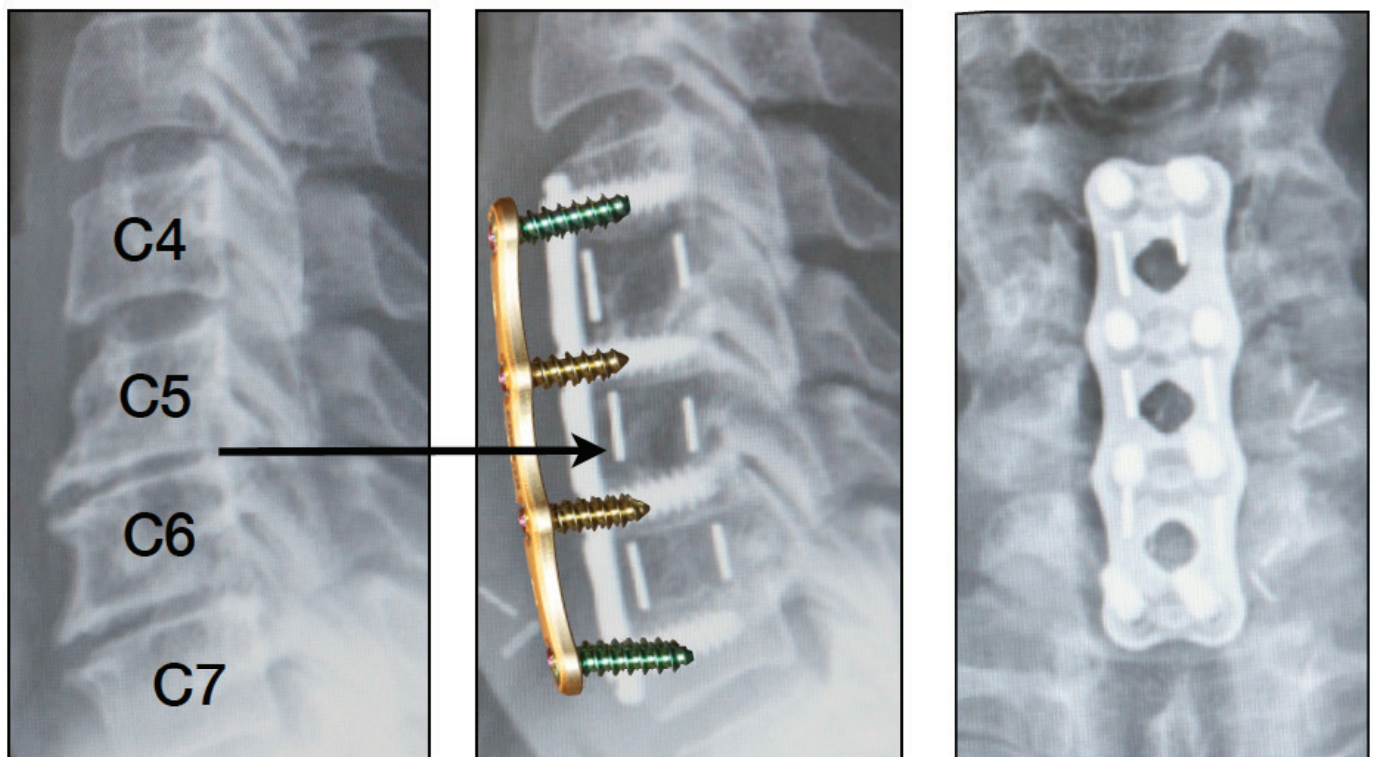

3 Level: C4/5, C5/6 & C6/7

King Cobra® & Copperhead® Cage

48 y/o HNP & Stenosis C4-7

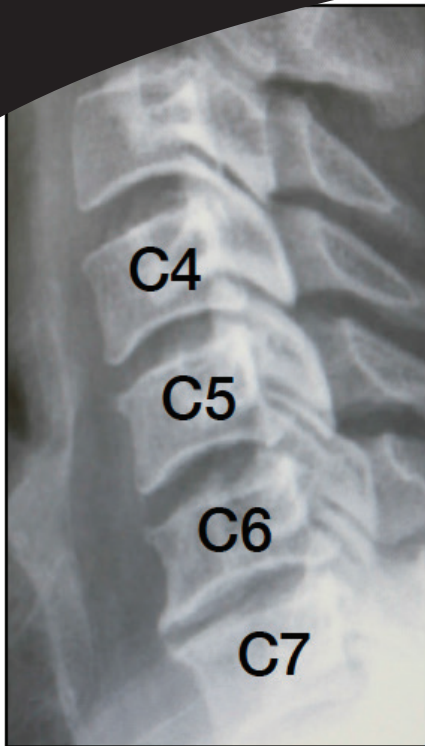

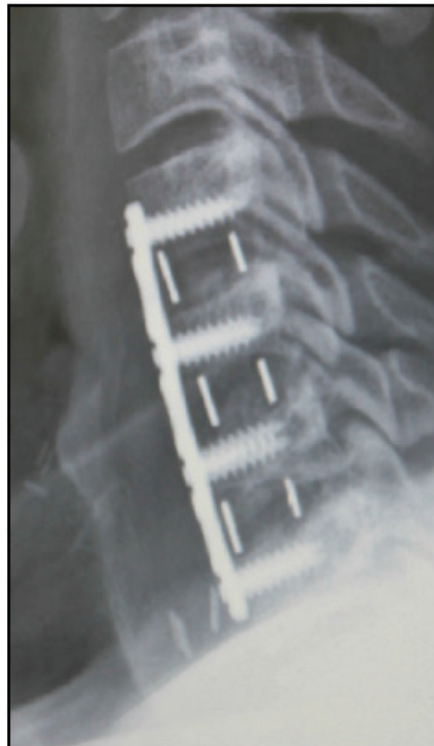

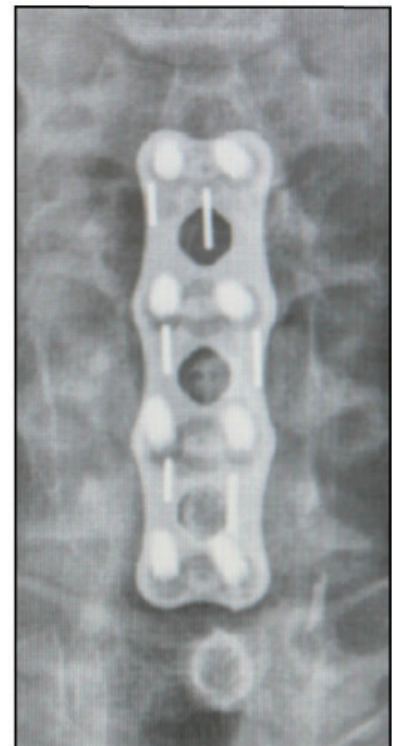

*45y/o HNP & Stenosis C4-7

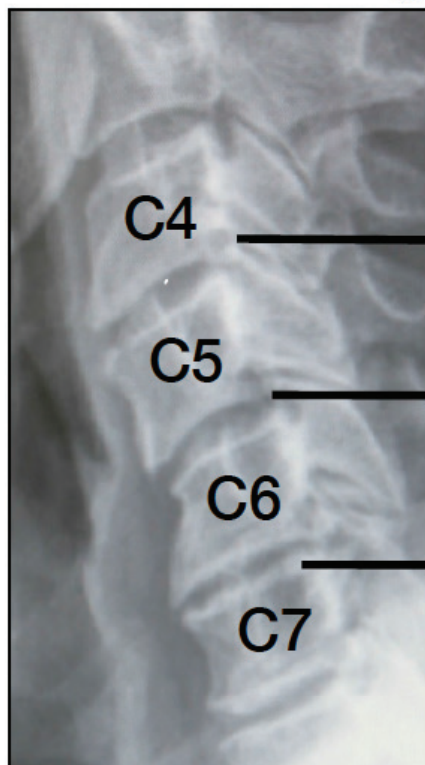

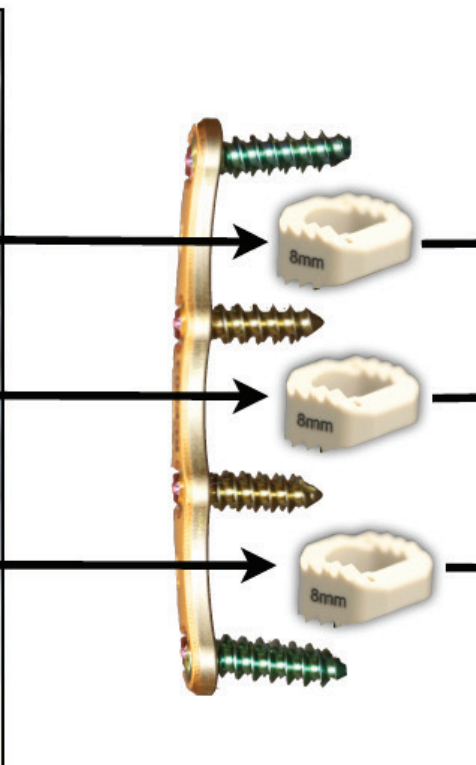

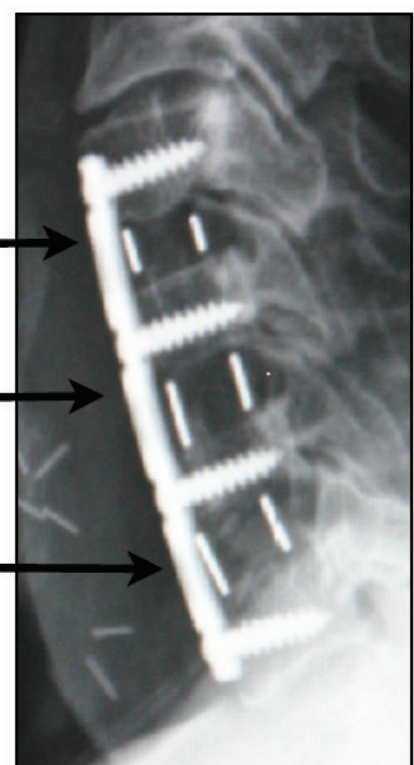

4 Level: C3/4, C4/5, C5/6 & C6/7 King Cobra® & Copperhead® Cage

58 y/o WM with DDD & Multi-Level Stenosis



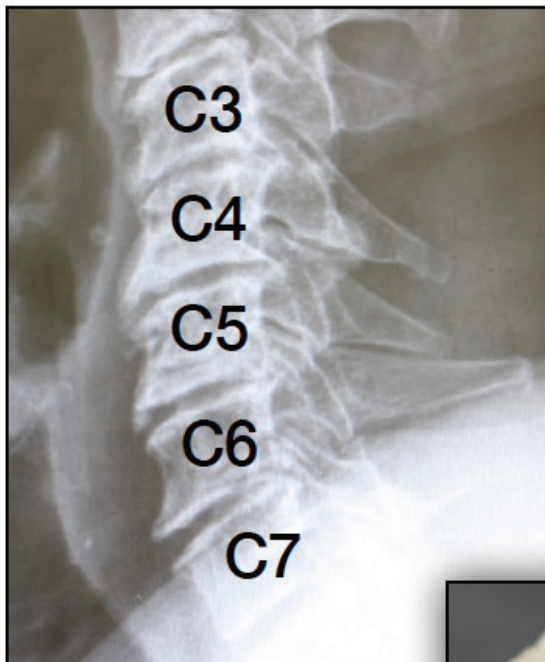

Pre-Op

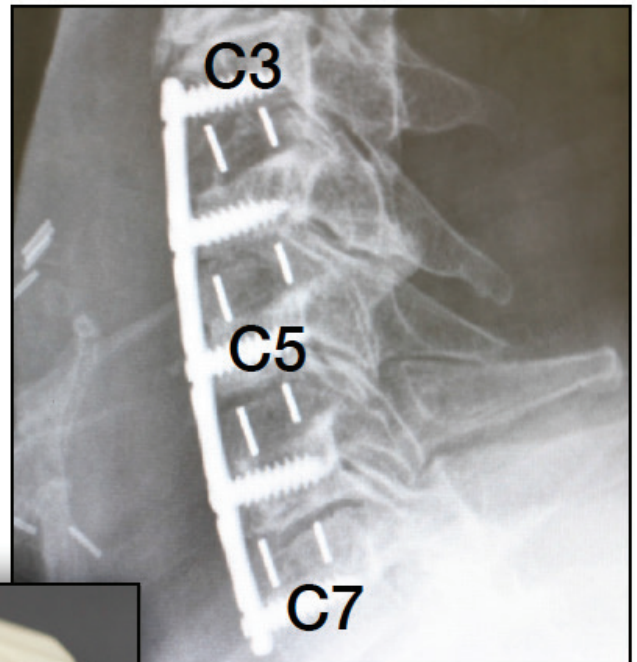

Post-Op

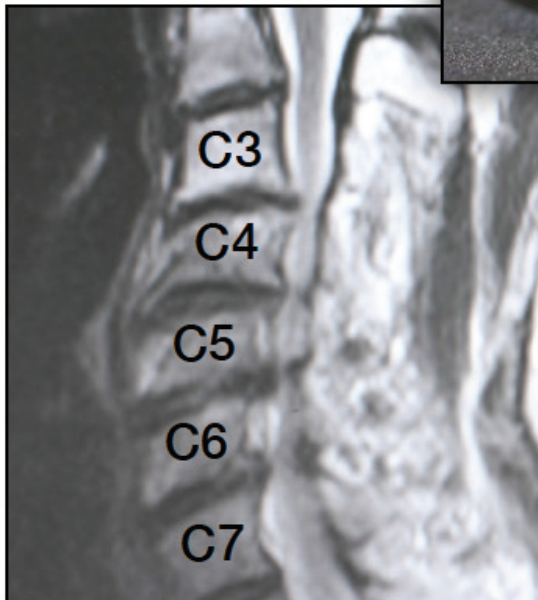

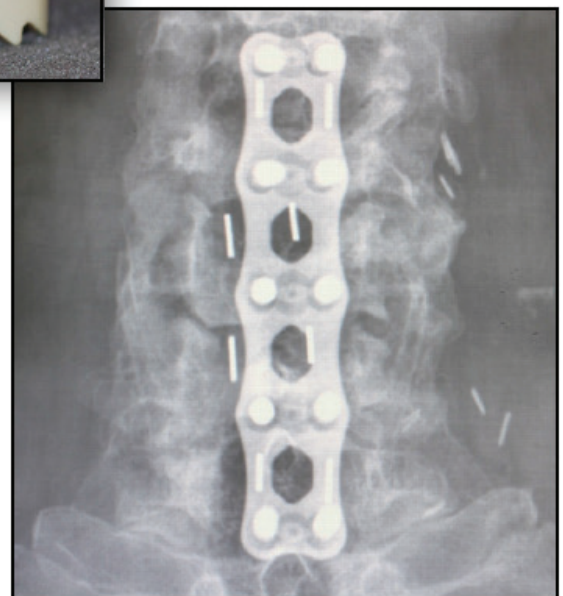

4 Level: C3/4, C4/5, C5/6 & C6/7 King Cobra® & Copperhead® Cage

59 y/o with previous fusion C5/6

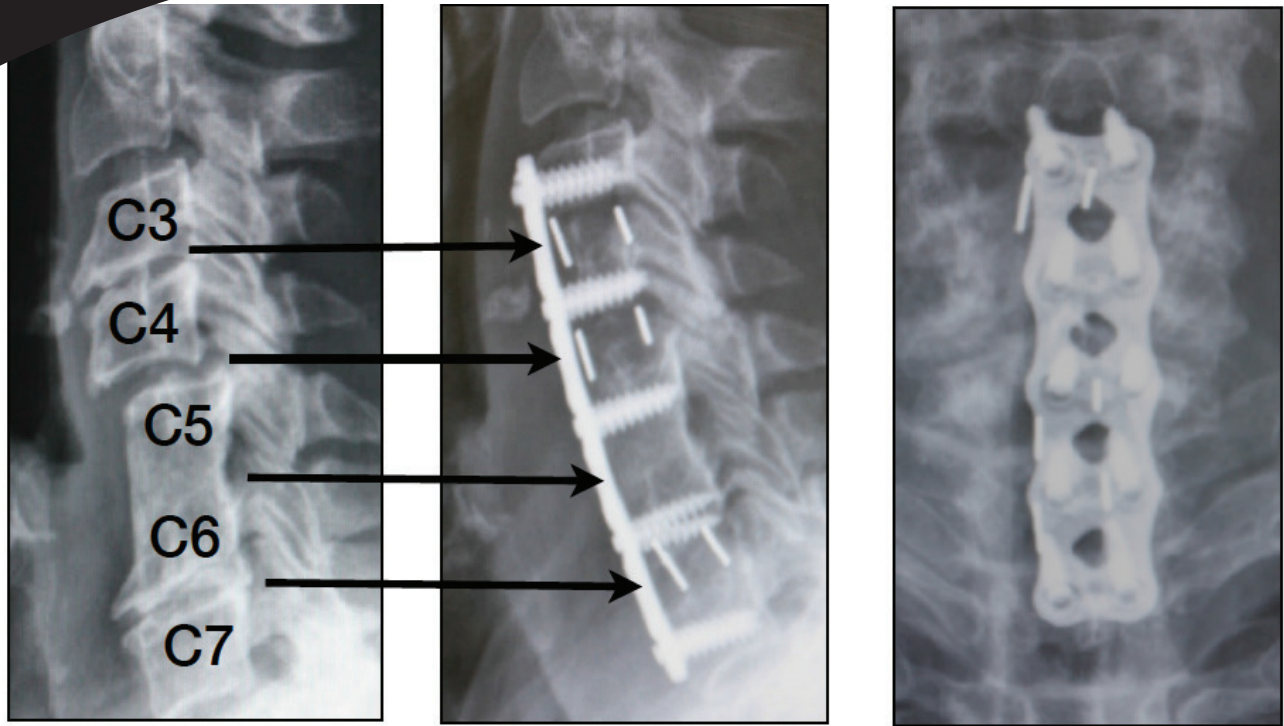

*63y/o Multi-level Stenosis

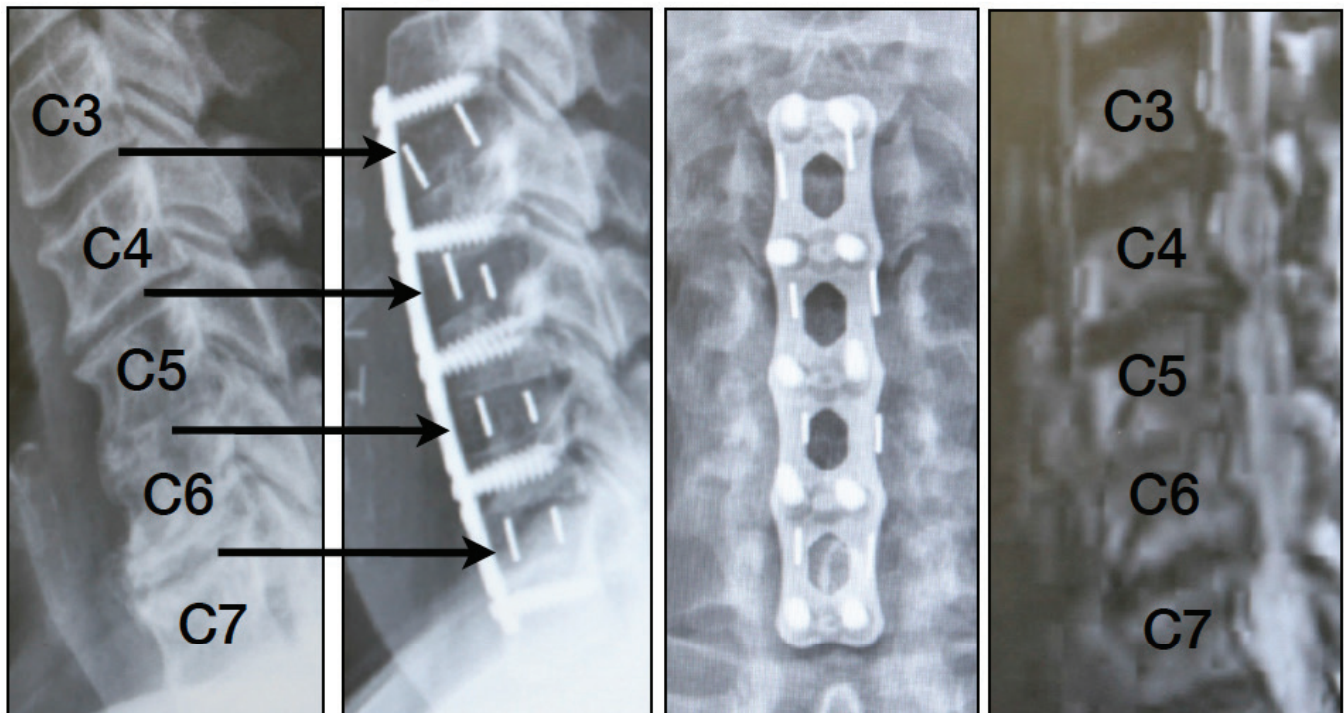

4 Level: C3/4, C4/5, C5/6 & C6/7 King Cobra® & Copperhead® Cage

55 y/o with Degenerative Disk & Stenosis



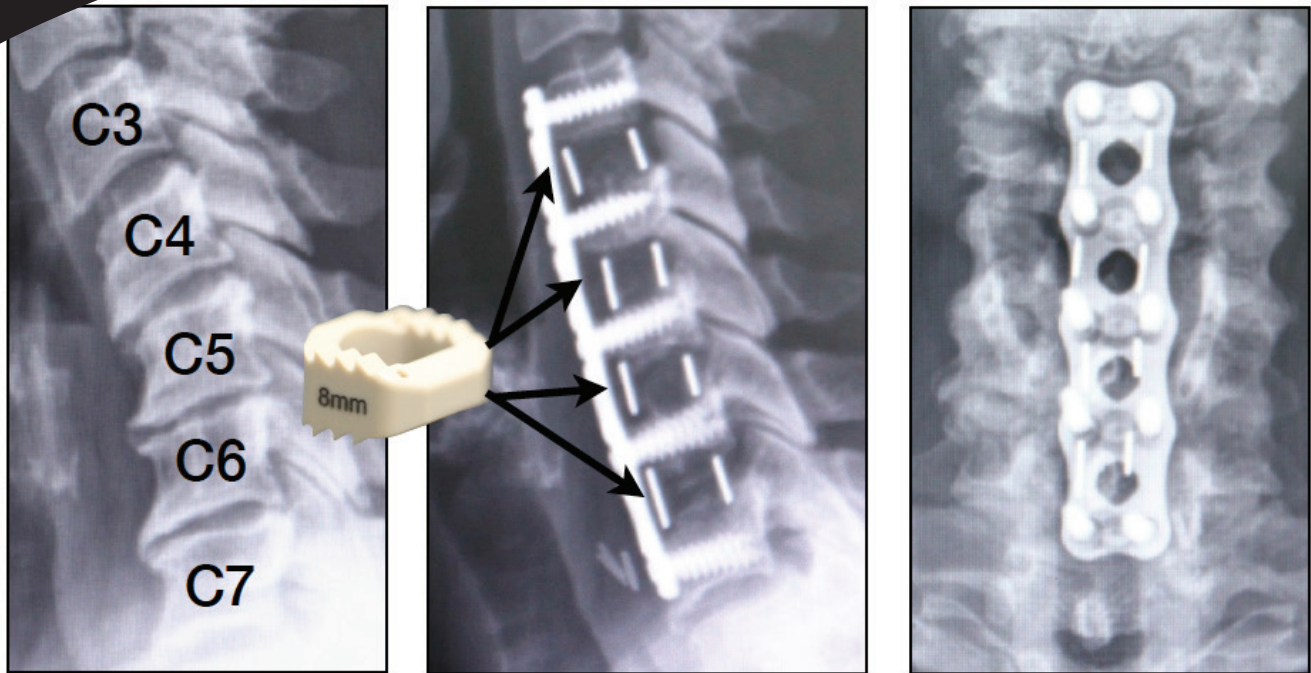

*68y/o C3-T1 Revision



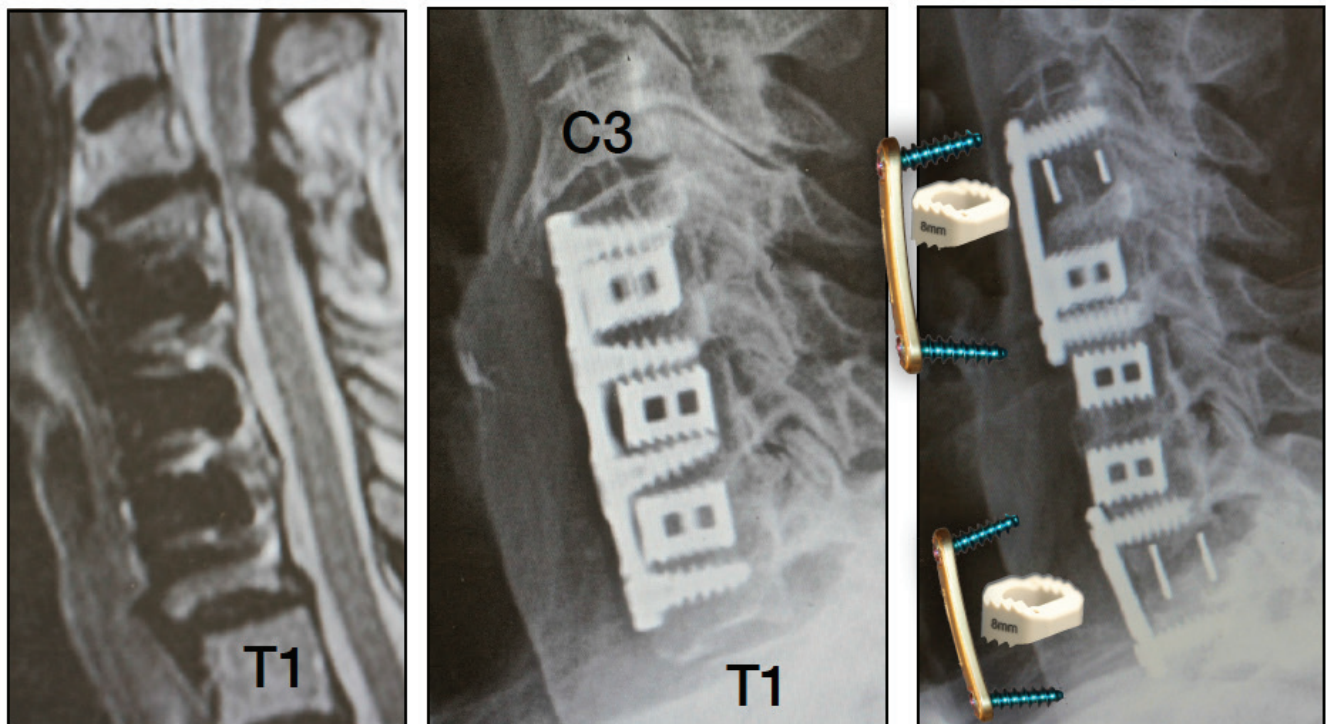

4 Level: Revision

King Cobra® & Copperhead® Cage

67 y/o with pseudoarthrosis & screw backing out



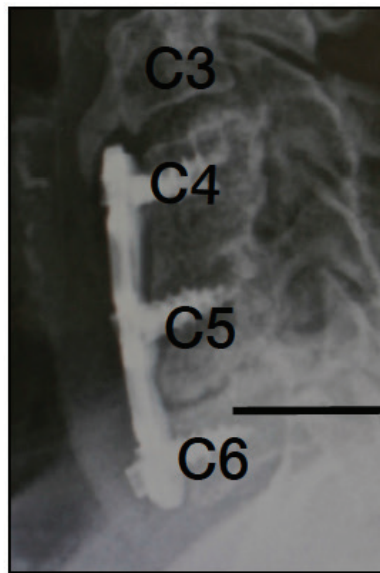

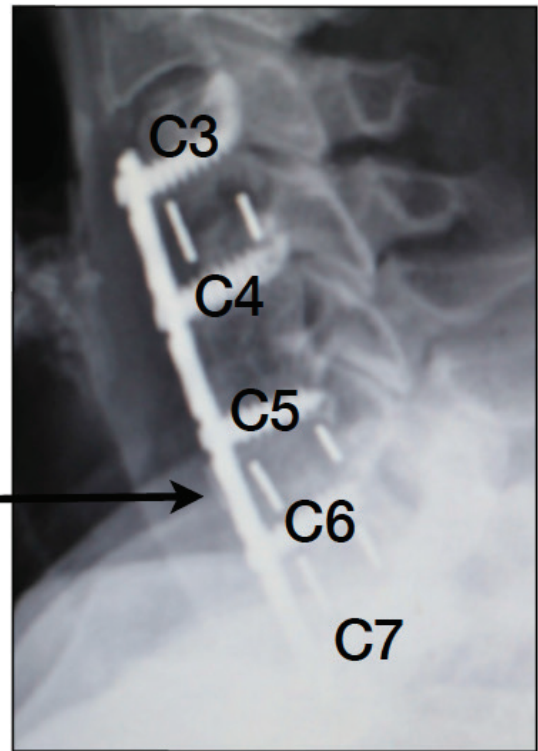

*64y/o with screw backing out C7

