PLIF Case 1

59 y/o L3/L5 Multi-level Stenosis



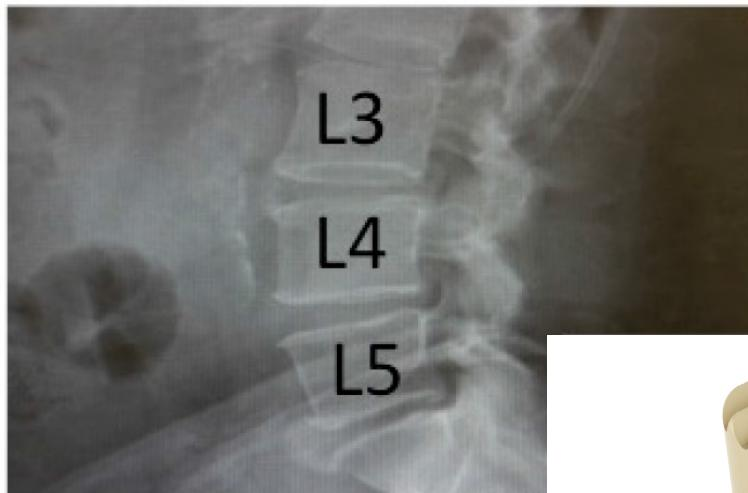

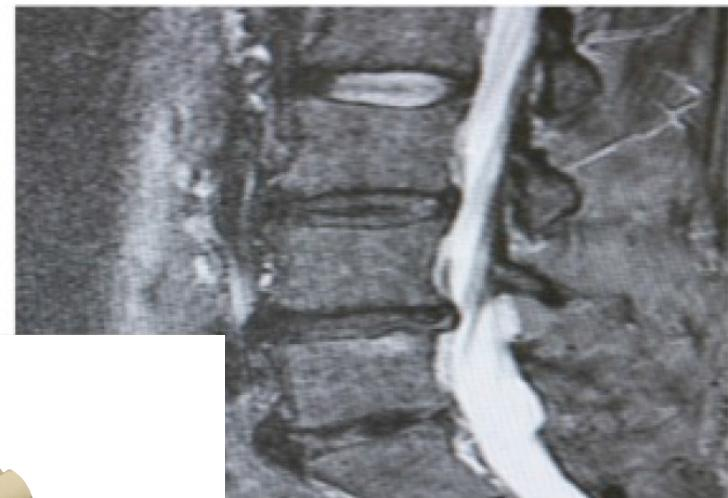

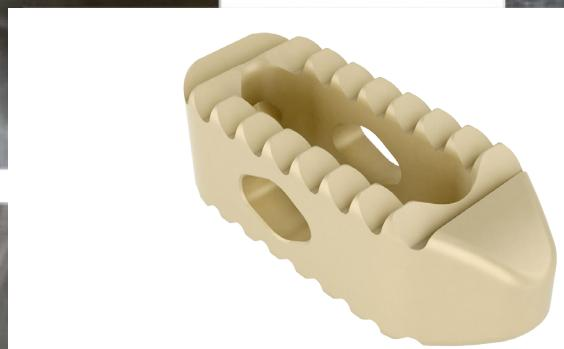

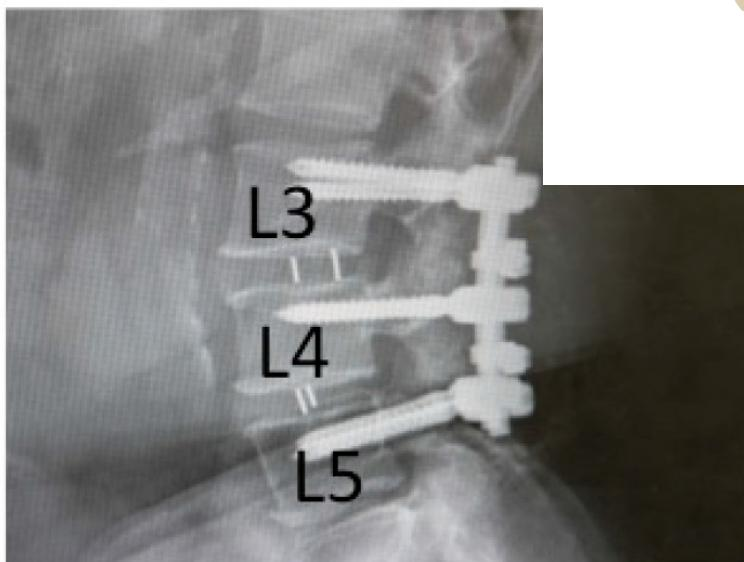

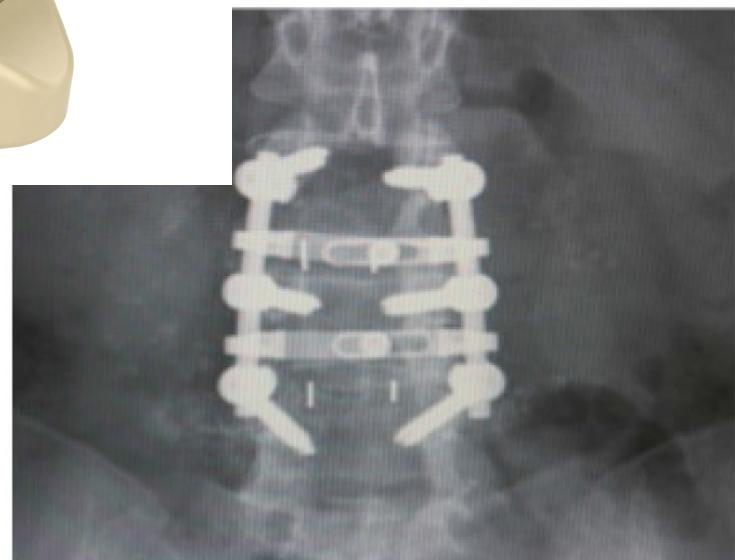

PLIF Case 2

53 y/o L4/S1 DDD & Stenosis



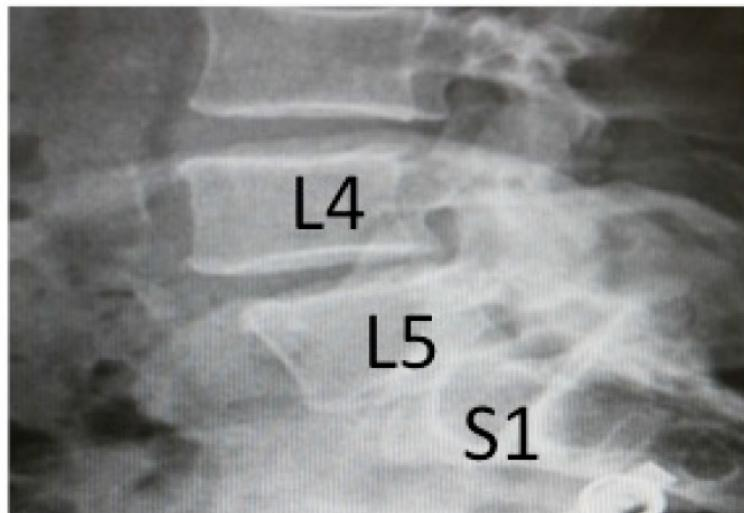

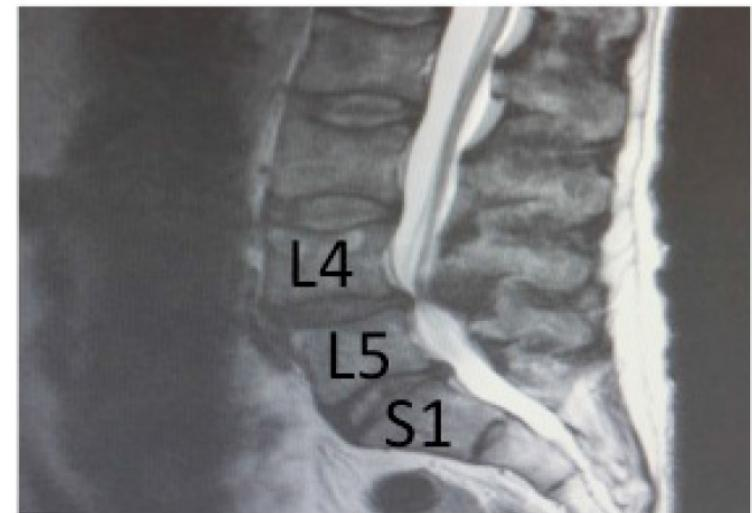

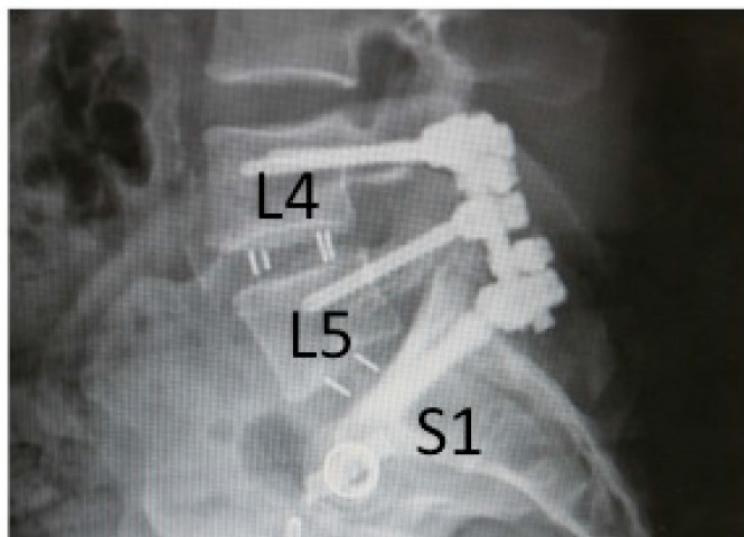

PLIF Case 3

56 y/o L4/L5 Spondylolisthesis



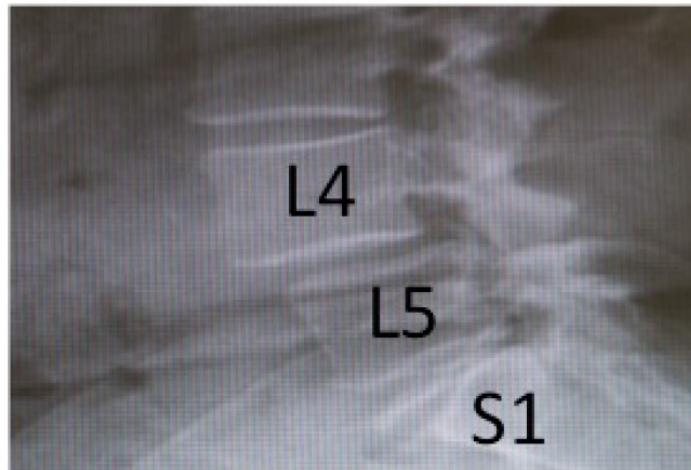

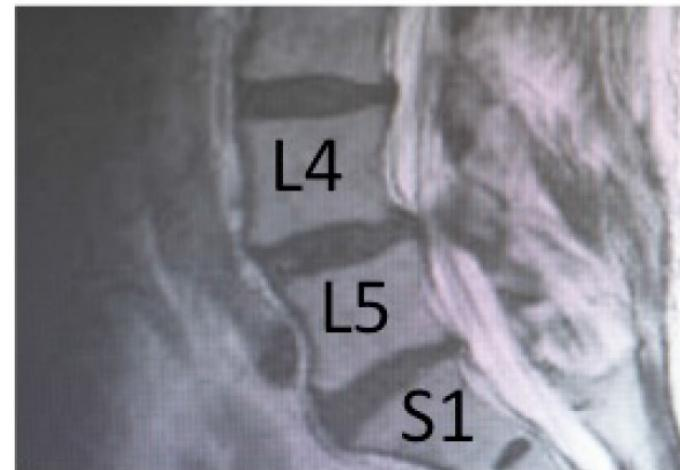

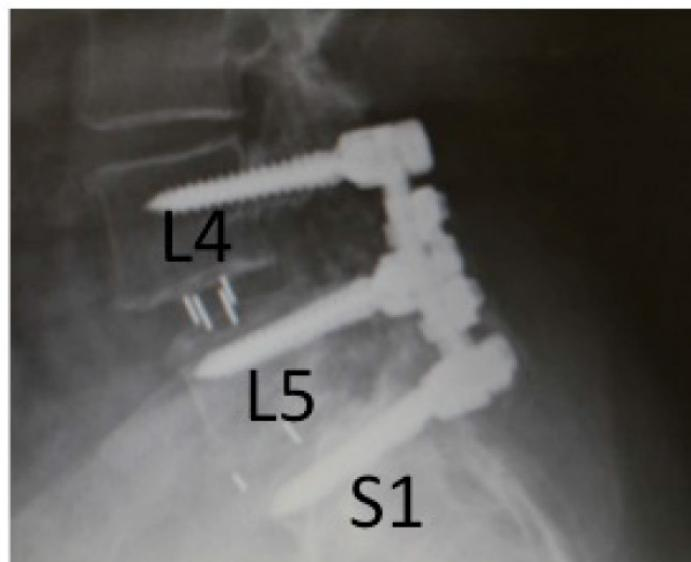

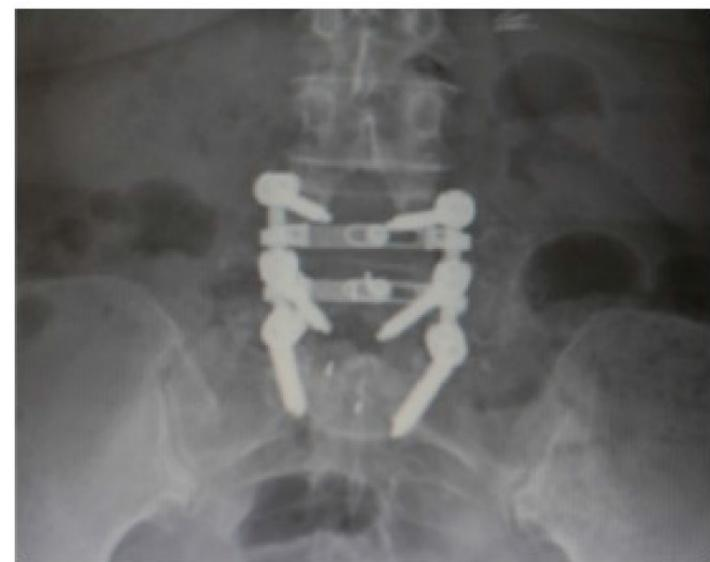

PLIF Case 4

62 y/o L4/5 Spondylolisthesis & Stenosis



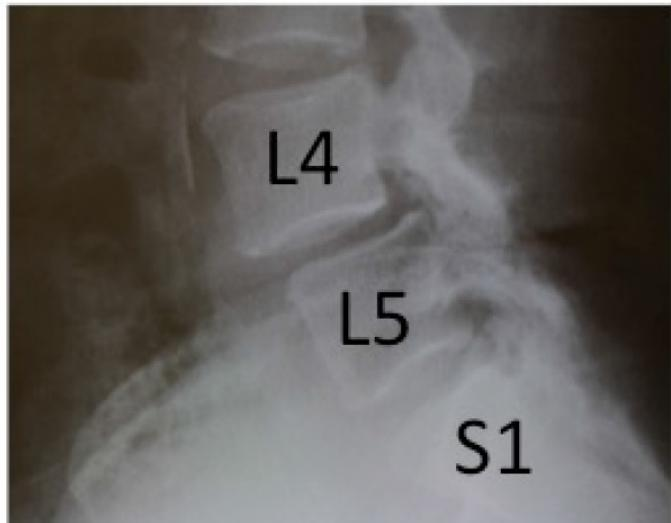

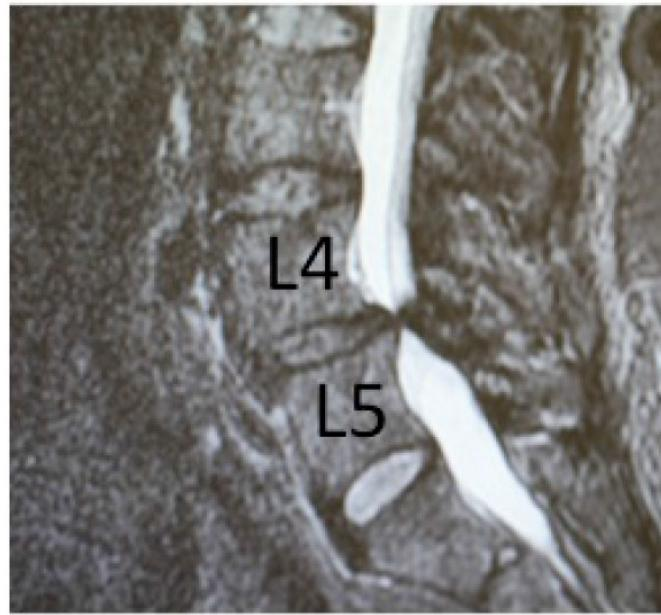

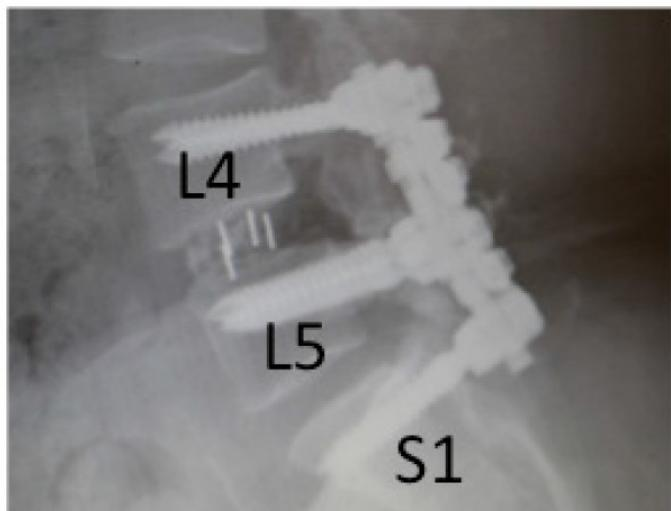

PLIF Case 5

63 y/o L4/L5 Spondylolisthesis & Facet Cyst



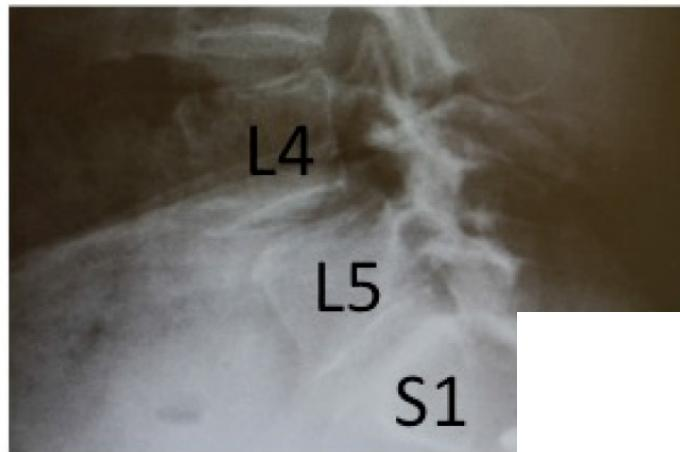

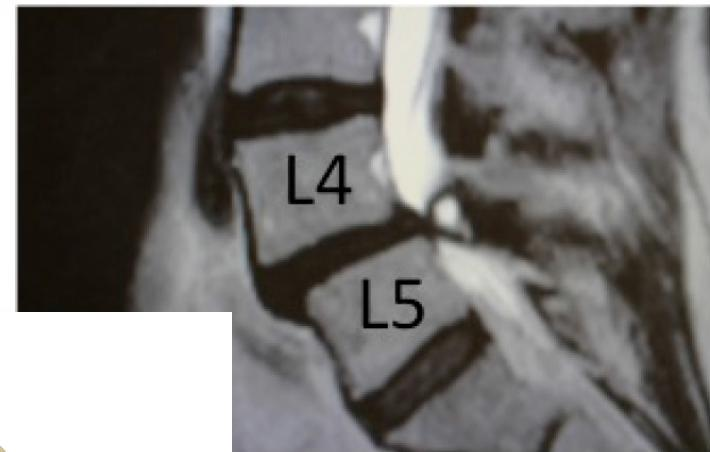

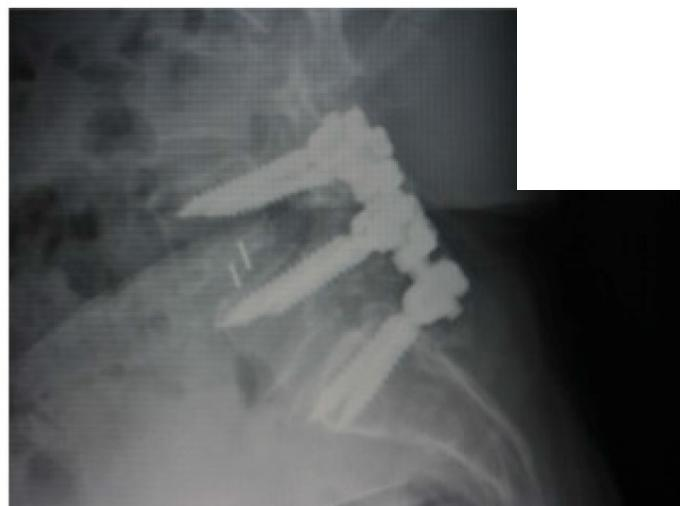

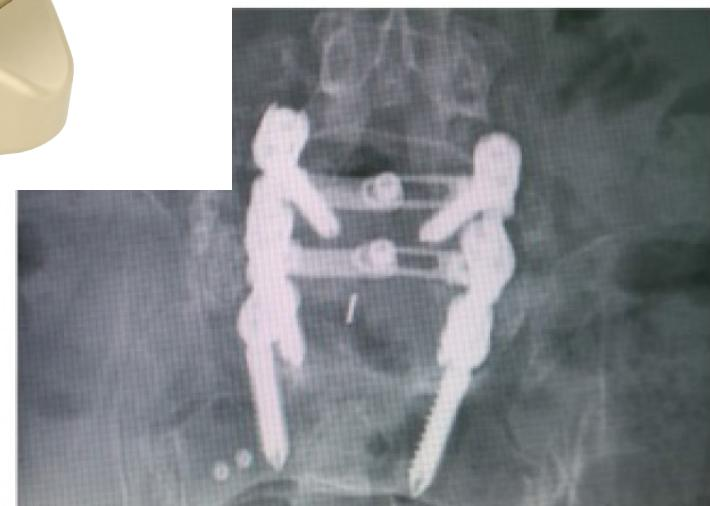

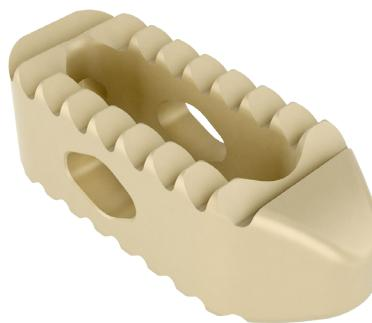

PLIF Case 5

54 y/o DDD. ALIF L5/S1 & PLIF L4/5



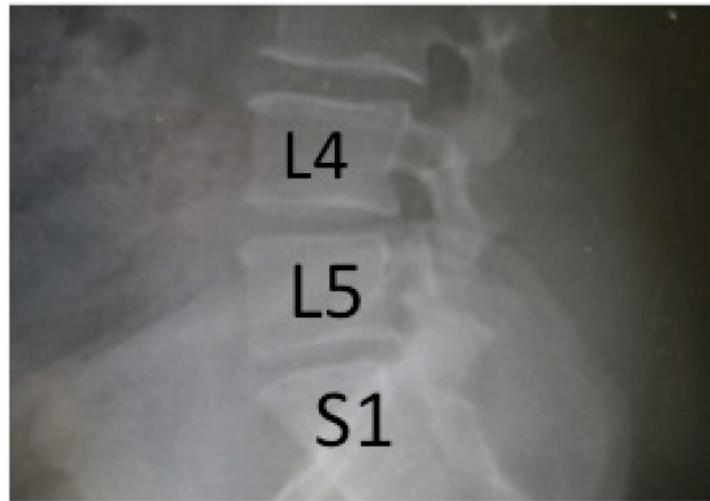

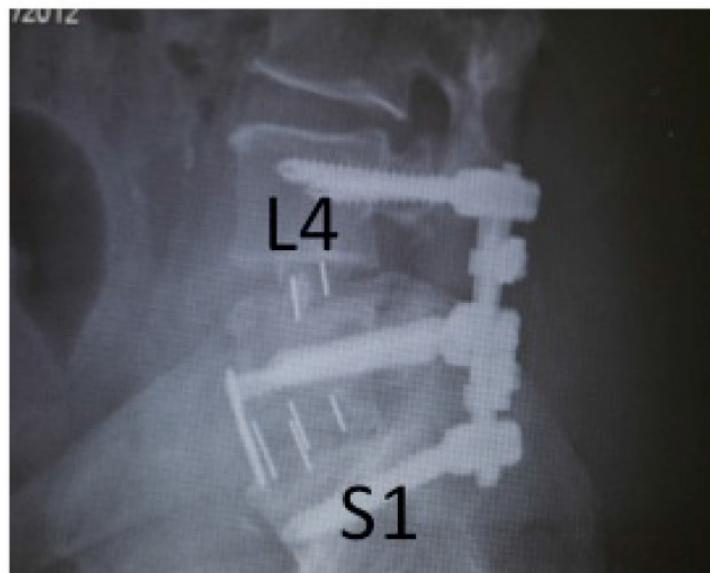

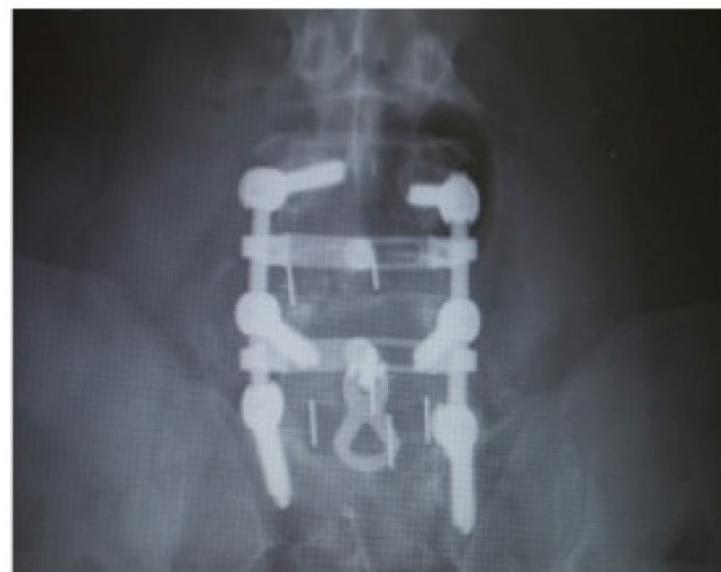

PLIF Case 7

70 y/o L3/S1 Unilateral Stenosis Symptoms



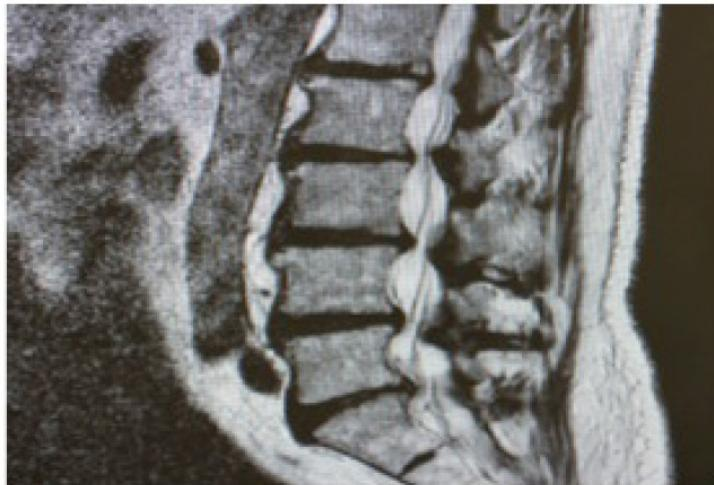

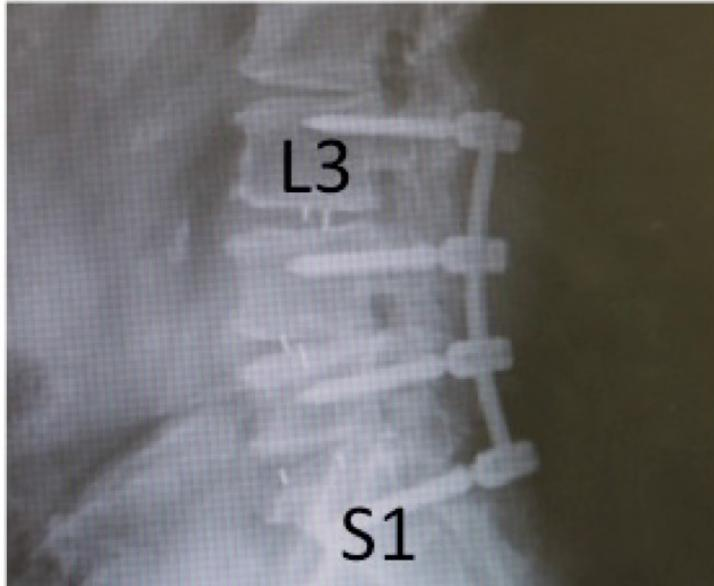

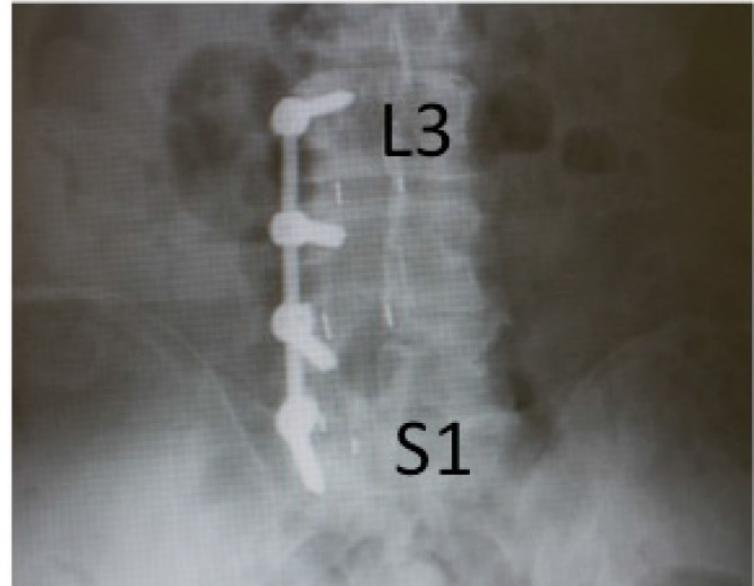

PLIF Case 8

67 y/o L3/S1 Unilateral Stenosis Symptoms

