TLIF Case 1

45 y/o with Disk Extrusion & L5/S1 Spondylosis



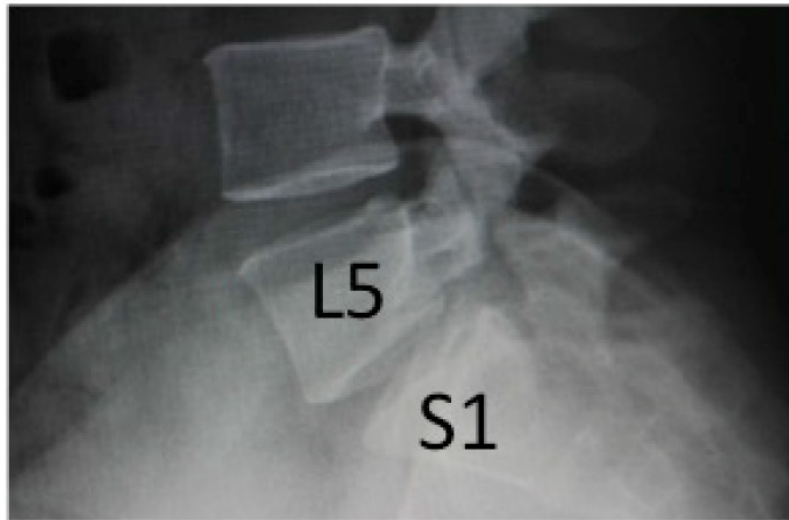

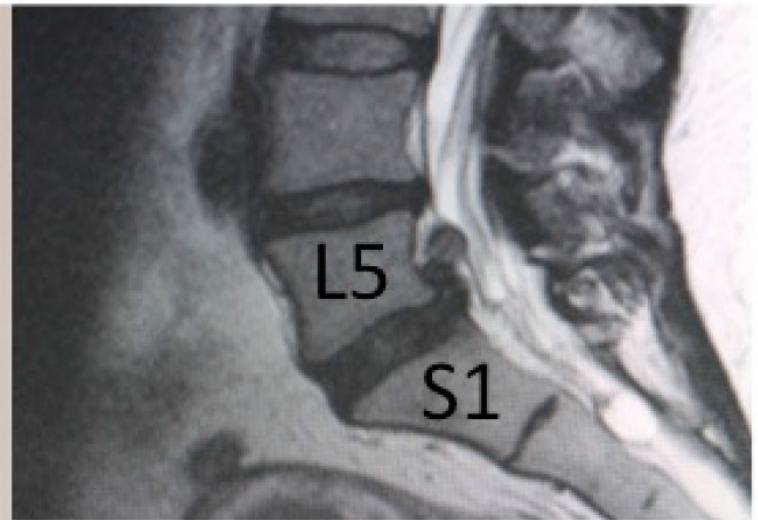

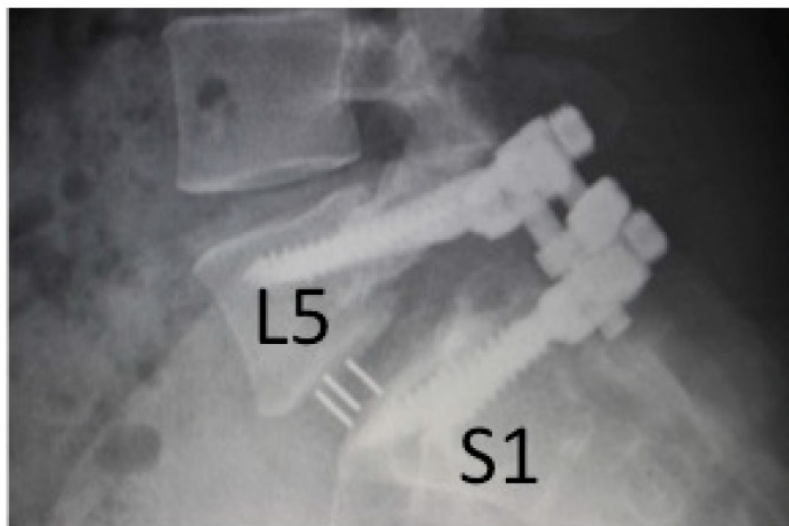

TLIF Case 2

71 y/o with Spondylolisthesis L4/L5



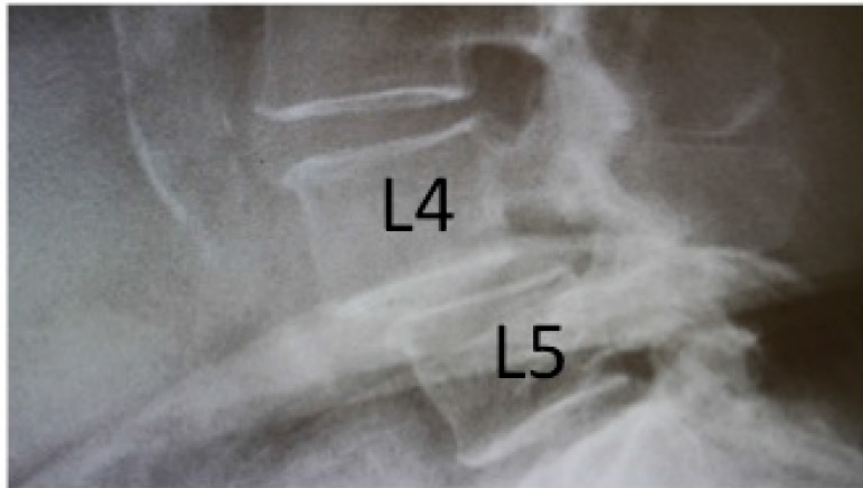

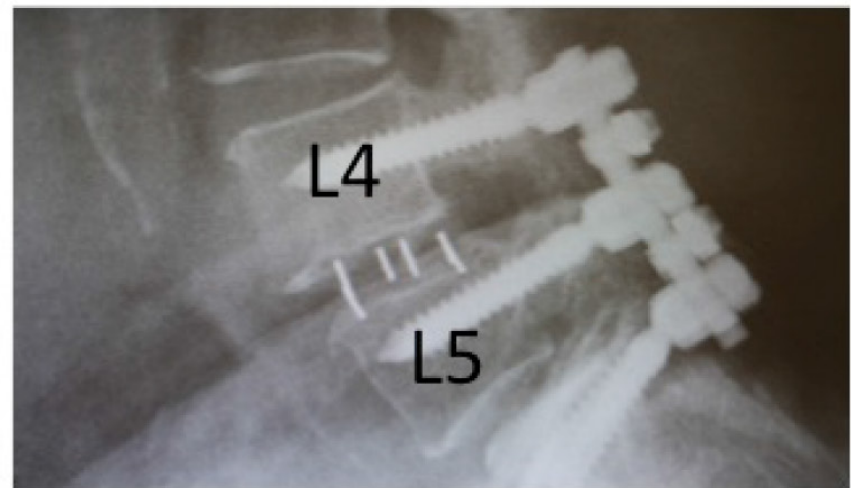

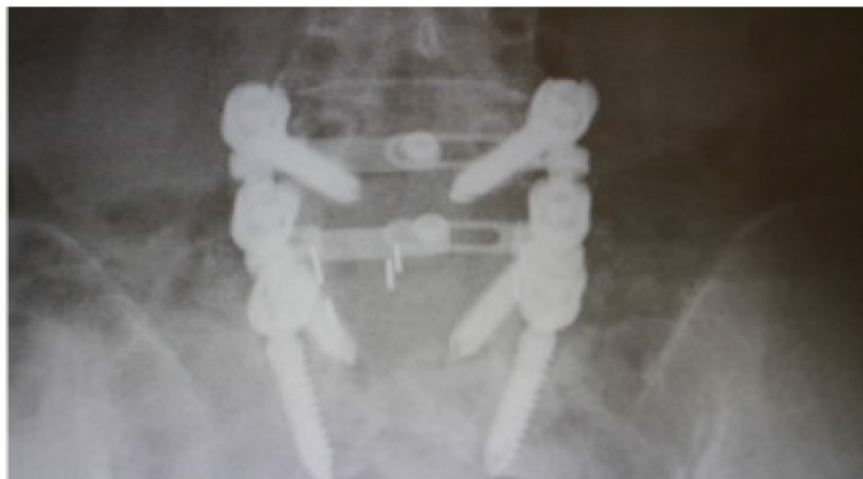

TLIF Case 3

50 y/o with Unilateral Radiculopathy & DDD



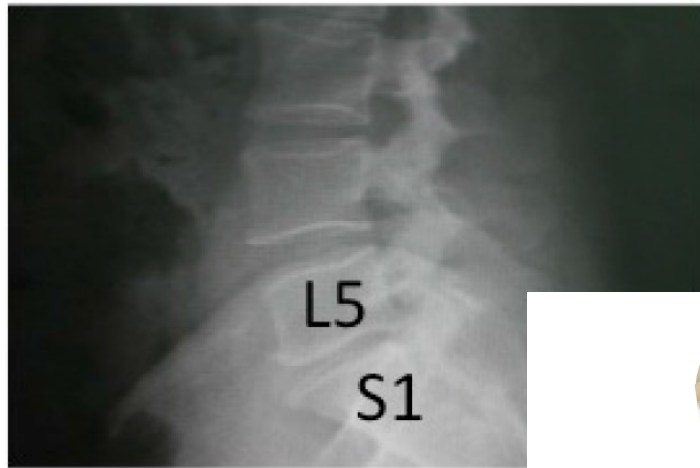

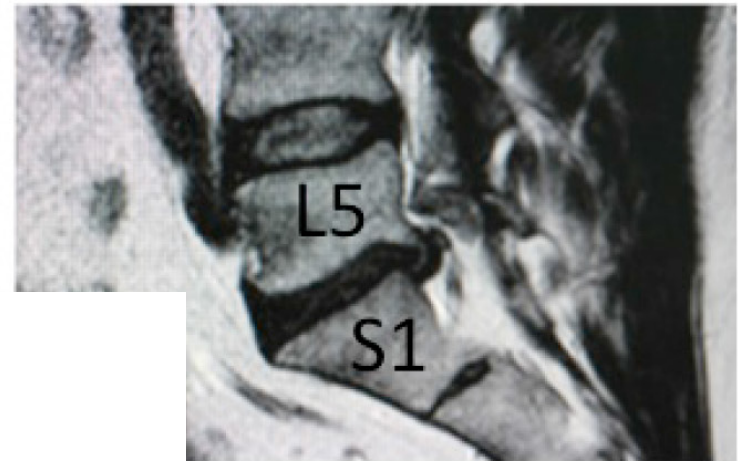

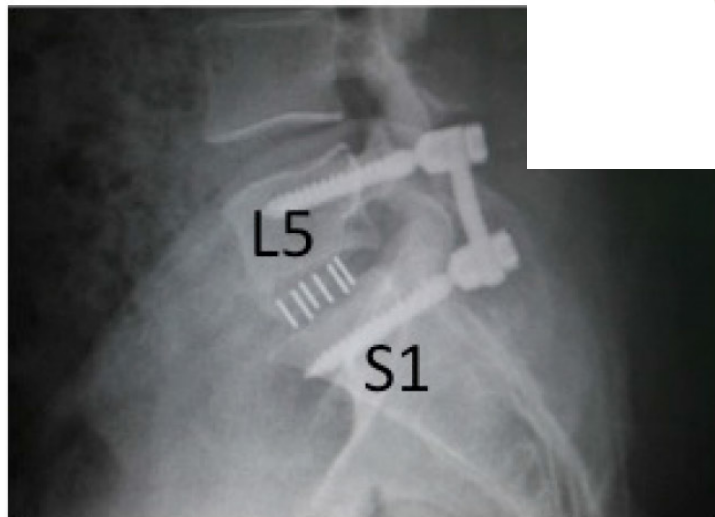

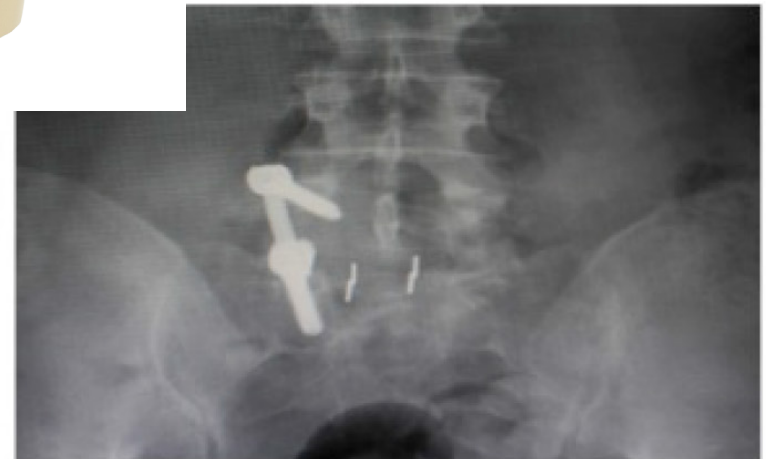

TLIF Case 4

57 y/o with Bilateral Radiculopathy & Stenosis



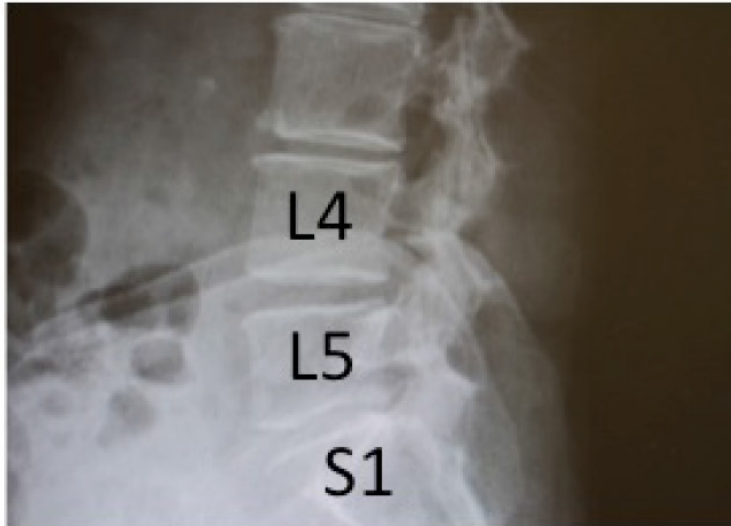

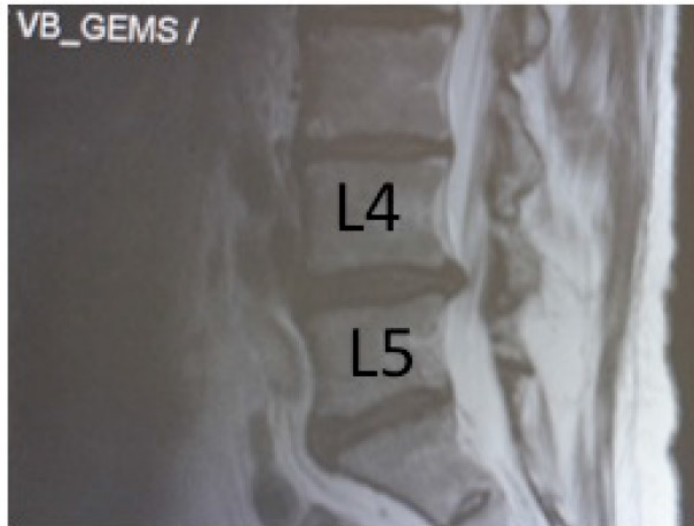

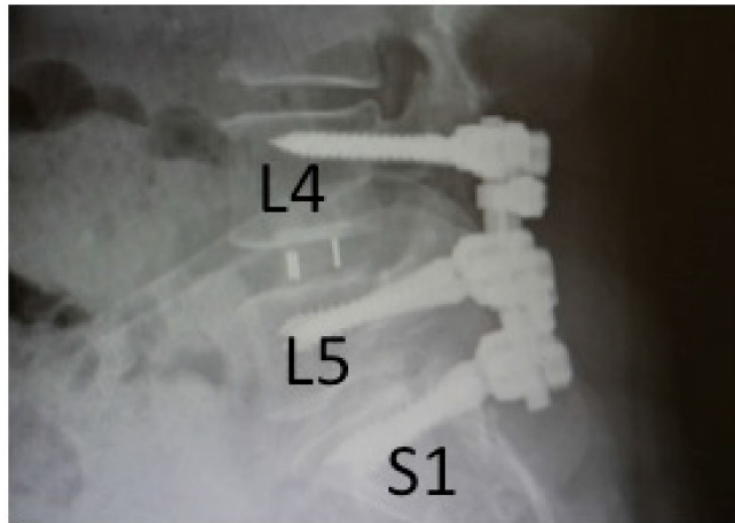

TLIF Case 5

59 y/o with DDD & Bilateral Radiculopathy L4/S1

